"Integrity without knowledge is weak and useless, and knowledge without integrity is dangerous and dreadful." Samuel Johnson (Sept 18, 1709-Dec. 13, 1874)

University of Alberta

Predictive Value of Magnetic Resonance Imaging of Disc Displacement for Temporomandibular Disorder Signs and Symptoms in a Pre-orthodontic Adolescent Patient Population

by

Marlon Alvaro Moldez

A thesis submitted to the Faculty of Graduate Studies and Research in partial fulfillment of the requirements for the degree of

Master of Science

in

Temporomandibular Disorders and Orofacial Pain

Faculty of Medicine and Dentistry

©Marlon Alvaro Moldez Fall 2009 Edmonton, Alberta

Permission is hereby granted to the University of Alberta Libraries to reproduce single copies of this thesis and to lend or sell such copies for private, scholarly or scientific research purposes only. Where the thesis is converted to, or otherwise made available in digital form, the University of Alberta will advise potential users of the thesis of these terms.

The author reserves all other publication and other rights in association with the copyright in the thesis and, except as herein before provided, neither the thesis nor any substantial portion thereof may be printed or otherwise reproduced in any material form whatsoever without the author's prior written permission.

EXAMINING COMMITTEE

Dr. Norman M.R. Thie, Dentistry

Dr. Paul Major, Dentistry

Dr Brian Nebbe, Dentistry

Dr. Giseon Heo, Dentistry

Dr. Sharon Warren, Rehabilitation Medicine

DEDICATION

This thesis is lovingly dedicated to my mother Norma Alvaro Moldez, most wonderful and compassionate mother anyone could ever have. Thank you so much Nanay for all the beautiful memories. You are my angel! I love you so much and I truly miss you.

ABSTRACT

The purpose of this retrospective study was to examine the predictive value of quantitative MRI disc displacement for changes of TMD signs and symptoms in a pre-orthodontic adolescent patient sample.

The sample consisted of fifty-five adolescent patients who had baseline temporomandibular joint MRI and longitudinal clinical records of TMD signs and symptoms. Thirty-eight were females and seventeen were males. The mean age was 12.9 ± 1.6 years (range 7.4-16.6).

Our analysis revealed that MRI right disc displacement has significant association with changes of ipsilateral joint locking. However, predictive value of disc displacement for changes of joint locking could not be analyzed due to small sample size. Nevertheless, MRI right disc displacement can distinguish subjects with persistent ipsilateral clicking from those who were persistently free of clicking from T1 to T2. These findings indicate that clinical assessment of right joint clicking is consistent with MRI determination of disc displacement.

ACKNOWLEDGEMENTS

Dr. Norman M.R. Thie, supervisor and mentor whose encouragement and expertise enabled me to complete this thesis.

Dr. Paul Major, committee member, whose expertise and guidance enabled me to develop an understanding of the subject.

Drs. Brian Nebbe, Giseon Heo and Sharon Warren, research committee members, for the wisdom and expertise in shaping this thesis.

Dr. Mark Armstrong Dr. Cynthia Blackman, Martin Parfitt, Ed Steinbring and Cathy Biggs for their valuable contribution to my clinical training.

Ms. Jill Dawe, clinic administrator (TMD/Orofacial Pain clinic) and friend who kindly kept my clinical duties on track.

Friends in Edmonton and elsewhere who supported me in any respect during the completion of the project: Grace and Eli Licardo, Ramon and Hermie Cifra, Denny and Jenny Padilla, Teofila Vergel, Lerma Mansilungan, Rowena Festin, Dr. Jack Sheridan and most especially to Sherry Lei Olandia for providing warmth and meaning to life.

Lastly, I offer my sincere gratitude to my Lord Jesus Christ, savior of my soul.

TABLE OF CONTENTS

| CHAPTER 1 | | | | |
|---|----|--|--|--|
| INTRODUCTION 1 | | | | |
| 1.1 GENERAL INTRODUCTION | 2 | | | |
| 1.1.1 MYOFASCIAL PAIN | 2 | | | |
| 1.1.1.1 CLINICAL FEATURES OF MYOFASCIAL PAIN | 3 | | | |
| 1.1.2 OSTEOARTHRITIS | 4 | | | |
| 1.1.2.1 CLINICAL FEATURES OF OSTEOARTHRITIS | 5 | | | |
| 1.1.3 INTERNAL DERANGEMENT | 6 | | | |
| 1.1.3.1 CLINICAL FEATURES OF INTERNAL DERANGEMENT | 6 | | | |
| 1.2 PROBLEM STATEMENT | 7 | | | |
| 1.3 RESEARCH QUESTIONS | 8 | | | |
| 1.4 NULL HYPOTHESES | 8 | | | |
| 1.5 LITERATURE REVIEW | 9 | | | |
| 1.5.1 TMJ ANATOMY | 9 | | | |
| 1.5.2 OSSEOUS TMJ ARTICULAR TISSUES | 9 | | | |
| 1.5.3 TMJ ARTICULAR DISC | 10 | | | |
| 1.5.4 PATHOGENESIS OF DISC DISPLACEMENT | 11 | | | |
| 1.5.5 DIAGNOSIS OF DISC DISPLACEMENT | 13 | | | |
| 1.5.5.1 RADIOGRAPHIC DIAGNOSIS | 13 | | | |
| 1.5.5.2 CLINICAL DIAGNOSIS | 14 | | | |
| 1.5.6 SIGNS & SYMPTOMS OF DISC DISPLACEMENT | 15 | | | |
| 1.5.7 MALOCCLUSION AND TMJ DD SIGNS AND SYMPTOMS | 17 | | | |
| 1.5.8 ORTHODONTICS & TMD SIGNS & SYMPTOMS | 18 | | | |
| 1.6 REFERENCES | 20 | | | |

| CHAPTER 2 | PAGE |
|--|------|
| PREDICTIVE VALUE OF MAGNETIC RESONANCE IMAGING OF | |
| DISC DISPLACEMENT FOR TEMPOROMANDIBULAR DISORDER | |
| SIGNS AND SYMPTOMS IN A PRE-ORTHODONTIC ADOLESCENT | |
| PATIENT POPULATION | 38 |
| 2.1 INTRODUCTION | 39 |
| 2.2 MATERIALS AND METHODS | 43 |
| 2.2.1 SUBJECTS | 43 |
| 2.2.2 MEASUREMENT OF DISC DISPLACEMENT | 46 |
| 2.2.3 EXAMINATION OF TMD SIGNS AND SYMPTOMS | 48 |
| 2.2.3.1 CERVICAL MUSCLE PAIN | 48 |
| 2.2.3.2 MASTICATORY MUSCLE PAIN | 48 |
| 2.2.3.3 JOINT CLICKING | 49 |
| 2.2.3.4 JOINT LOCKING | 49 |
| 2.2.3.5 CREPITUS | 49 |
| 2.2.3.6 JOINT PAIN | 49 |
| 2.2.3.7 LIMITED MANDIBULAR MOVEMENTS | 50 |
| 2.2.3.8 MANDIBULAR DEVIATION | 50 |
| 2.3 STATISTICS | 52 |
| 2.4 RESULTS | 54 |
| 2.5 DISCUSSION | 69 |
| 2.6 REFERENCES | 74 |

| CHAPTER 3 | PAGE |
|-----------------------------------|------|
| 3.1 INTRODUCTION | 81 |
| 3.2 STUDY LIMITATIONS | 82 |
| 3.3 CLINICAL IMPLICATIONS | 84 |
| 3.4 DIRECTIONS FOR FUTURE STUDIES | 85 |
| 3.5 REFERENCES | 88 |

LIST OF TABLES

PAGE

| Table 2.0 | TMD SS Nominal Scores | 51 |
|------------|---|----|
| Table 2.1A | Frequency of Limited Mandibular Movements | 55 |
| Table 2.1B | Frequency of TMD Signs and Symptoms | 56 |
| Table 2.2 | Frequency of TMD SS According to Gender | 57 |
| Table 2.3 | Frequency of Changed/Unchanged TMD SS From T1 to T2 | 59 |
| Table 2.4 | Frequency of Categories Defined by Nominal Scores | 60 |
| Table 2.5A | Binary Logistic Regression | 62 |
| Table 2.5B | Relationship Between RDD & Changes of Joint Locking | 63 |
| Table 2.5C | Accuracy Rate of RDD for Ipsilateral Changes of Joint Locking | 64 |
| Table 2.6A | Multinomial Regression Analysis | 66 |
| Table 2.6B | Relationship Between RDD & Categories of Right Clicking | 67 |
| Table 2.6C | Accuracy Rate of MRI RDD for Categories of Right Clicking | 68 |

LIST OF FIGURES

PAGE

| Figure 2.0 | Subject Inclusion - Exclusion Criteria | 45 |
|------------|--|----|
| Figure 2.1 | Measurement Scheme for MRI DD | 47 |
| Figure 2.2 | Steps in Logistic Regression | 53 |

LIST OF ABBREVIATIONS

| Ach | Acetylcholine |
|------------------|-------------------------------------|
| APS | Average Pain Sensitivity |
| ARS | Anterior Repositioning Splint |
| BN | Brian Nebbe |
| CMP | Cervical Muscle Pain |
| COMT | Catecholamine-O-Methyltransferase |
| DD | Disc Displacement |
| DDWR | Disc Displacement With Reduction |
| DDWOR | Disc Displacement Without Reduction |
| ECM | Extracellular Matrix |
| HA | Hyaluronic Acid |
| HPS | Higher Pain Sensitivity |
| LDD | Left Disc Displacement |
| LPS | Low Pain Sensitivity |
| LTR | Local Twitch Response |
| MMP | Masticatory Muscle Pain |
| MRI | Magnetic Resonance Imaging |
| MTrPs | Myofascial Trigger Points |
| NIH | National Institute of Health |
| PLA ₂ | Phospholipase A ₂ |
| RDD | Right Disc Displacement |
| SCM | Sternocleidomastoid |
| T1 | Time 1 (Initial) |
| T2 | Time 2 (Follow up over 4years) |
| TMD | Temporomandibular Disorder |
| TMJ | Temporomandibular Joint |

CHAPTER 1

INTRODUCTION

1.1 GENERAL INTRODUCTION

Temporomandibular disorders (TMDs) are medical and dental conditions affecting the temporomandibular joints (TMJs) and/or the masticatory muscles as well as the contiguous tissue structures⁽¹⁾. TMD pain has a prevalence of about 8% in males and 15% in females of all ages in North American population⁽²⁾ and is an etiological factor for psychosocial impairment and decreased quality of life in a significant segment of the clinical population⁽²⁾. According to the research diagnostic criteria (RDC)⁽³⁾. the primary subtypes of TMDs are myofascial pain, internal TM joint derangement and osteoarthritis. These conditions produce overlapping TMD signs and symptoms affecting the jaw muscles and the joint in front of the ear, or inside the ear⁽⁴⁻⁷⁾. Huang et al⁽⁸⁾ interviewed and examined 592 Caucasian adult individuals according to RDC and classified them into the following groups: pain-free (41.6%), myofascial pain only (20.7%), arthralgia only (4.3%), and myofascial pain with arthralgia (33.5%). Based on clinical examination, 31% of the subjects in the three pain groups had diagnosis of disc displacement, as did 12% of the pain-free subjects.

1.1.1 MYOFASCIAL PAIN

Myofascial pain is characterized by tender muscle spots referred to as myofascial trigger points (MTrPs) which can be palpated within taut bands of skeletal muscle as 3–6mm firm and hyperirritable nodules⁽⁹⁾. Trigger points have been associated with sustained and/or repetitive muscle

overload^(0,10) which stimulates muscle free nerve endings to release excessive amount of acetylcholine (ACh) at the motor endplate. Consequently, ACh depolarizes the post-junctional membrane of the muscle fiber resulting in sarcomere contraction^(10,11). This contraction increases local energy consumption and reduces local circulation, a condition that leads to ischemia and hypoxia. The local ischemia initiates the release of substances that sensitize nociceptors and in turn, induces the release of neurovasoreactive chemicals such as prostaglandin, bradykinin, capsaicin, serotonin, and histamine that sensitize muscle afferent nerve fibers⁽¹⁰⁾, which in turn, increase ACh release, sustaining the cycle. The affected muscle is painful to stretching which makes the patient protect the muscle through poor posture and sustained contraction⁽¹²⁾.

1.1.1.1 Clinical Features of Myofascial Pain

The clinical features of myofascial pain are palpable taut band of muscle with localized tenderness, a characteristic pain referral pattern occurring when pressure is applied and a local twitch response to snapping palpation of the trigger point⁽⁹⁾. Patients who have active trigger points usually report regional and persistent pain that often results in a decreased range of motion while patients with latent trigger points present with hypersensitivity only when subjected to palpation^(13,14). Mechanical stimulation of the 'taut band' by needling or rapid transverse pressure often elicit a local twitch response (LTR)⁽¹⁵⁾ defined as brisk contraction by a group of muscle fibers in a taut band containing a trigger point⁽¹⁶⁾. The LTR has been described as a spinal reflex⁽¹⁷⁾ indicating that its transmission depends mainly on the central nervous system with a possible minor degree of local transmission.

TMDs may present with trigger points in masseter, pterygoid, upper trapezius and upper sternocleidomastoid muscles⁽¹⁸⁾. Active myofascial trigger points in the face and neck can produce tension-type headaches^(19,20) and migraines⁽¹⁸⁾. The zone of reference of trigger points in sternocleidomastoid, trapezius, splenius capitis and anterior temporalis are localized in the supraorbital areas and the anterior temporalis, trapezius and splenius capitis are in the temple area⁽¹³⁾.

1.1.2 OSTEOARTHRITIS

Osteoarthritis (OA), also referred to as degenerative joint disease (DJD), results from an imbalance between degenerative and reparative processes. This results in the progressive degradation of extracellular matrix (ECM) of cartilage with secondary inflammatory components⁽²¹⁾. If the functional demands of the TMJ complex are exceeded, the collagen fibrils in the articular tissues are fragmented allowing the proteoglycan-water molecules to swell which results in softening of the articular surface, a condition termed as chondromalacia⁽²²⁾. This condition is reversible. However, if excessive loading continues, regions of fibrillation develops,

resulting in focal roughening of the articular surfaces and breakdown of subchondral tissues⁽²²⁾. These osteoarthritic changes alter the lubricating properties of the articular surface and may lead to adhesion of the articular surfaces, causing strains on the discal ligaments and eventually lead to disc displacements. De leeuw et al⁽²³⁾ observed that in TMJs with reducing disc displacement, no or mild radiographically visible destructive changes develop, even if this condition persists for several decades. On the other hand, in TMJs with permanent disc displacement, extensive radiographically degenerative changes are frequently visible ⁽²³⁾.

1.1.2.1 Clinical Features of Osteoarthritis

Osteoarthritis is diagnosed clinically by the presence of joint pain, tenderness, crepitation and limitation of mandibular movements. Radiographically, it presents with distinct osseous changes such as erosions and osteophytes⁽²⁴⁾. Erosions represent the early stage of osteoarthritis and are seen radiographically as decreased density of the cortical and subcortical layers of the condyle⁽²⁵⁾. Osteophytes are formed as adaptive response in an attempt to stabilize the joint and withstand undue joint loading⁽²⁶⁾. According to the appearance of condyle on transpharyngeal radiographs, osteoarthritis has destructive phase characterized by erosion and a reparative phase by remodeling processes. Bone changes take place within 1-3 years followed by repair. Once repair occurs, the healing is stable⁽²⁷⁾. Kurita et al⁽²⁸⁾ showed that

radiographically visible degenerative changes were arrested or slowed if the symptoms and signs were resolved or reduced.

1.1.3 INTERNAL DERANGEMENT

Disturbance in the normal anatomical disc-condyle relationship results in internal derangements of the TMJ⁽²⁹⁾. Internal joint derangement is an orthopedic term defined as a localized mechanical fault interfering with smooth joint movement⁽³⁰⁾. Structural surface irregularities, ankylosing conditions (adherence, adhesion, ankylosis), disc-condyle derangements (subluxation, luxation), loose bodies, and disc derangements (disc displacement, disc perforation)⁽³¹⁾ are types of internal derangement of the TMJ. Disc displacement is the most common^(32,33) and the most frequent subtype is anterior and/or medial displacement⁽³⁴⁾. Lateral displacements also occur⁽³³⁾. A few cases of posterior displacement have also been reported⁽³⁵⁾.

1.1.3.1 Clinical Features of Internal Derangement

Internal derangement alters the normal function of the TMJ which can be observed from its clinical presentations. The frequent clinical signs and symptoms are joint sounds, mandibular deviation or deflection and limitation of the range of mandibular movements⁽³⁶⁾, joint pain and masticatory muscle pain⁽³⁷⁾.

1.2 PROBLEM STATEMENT

Disc displacement of the TMJ may develop early in life⁽³⁸⁾. According to Nebbe et al⁽³⁹⁾, it is present in 46% and 36% symptomatic adolescent males and females respectively. It may produce joint sounds on mouth opening and/or closing⁽⁴⁰⁾ and decreased mouth opening⁽³⁾. It may progress and cause TMD signs and symptoms that may fluctuate with time⁽⁴¹⁾ and increase in frequency and severity in the second decade of life⁽⁴²⁾. Severe TMD signs and symptoms do not improve spontaneously and may be refractory to treatment⁽⁴³⁾.

Historically, disc displacement of the TMJ was described as a progressive disorder⁽⁴⁴⁻⁴⁶⁾. In the 1950s, Ireland⁽⁴⁷⁾ believed that disc displacement typically progressed to osteoarthritis. Subsequent publications⁽⁴⁸⁻⁵⁰⁾ theorized that disc displacement exposed the underlying articular tissues to excessive loading which inevitably led to degenerative changes. On the other hand, longitudinal data revealed that disc displacement may not progress in majority of cases⁽⁵¹⁾. The signs and symptoms associated with disc displacement with reduction and without reduction often improve over time without therapy^(52,53). Although epidemiological evidence shows that disc displacement is not a progressive condition in the majority of cases⁽⁵¹⁻⁵³⁾, it is not clear which patients have the greatest risk for progressing to more advanced stages⁽⁵⁴⁾. Therefore, understanding the course of disc

displacement and its associated signs and symptoms is important clinical information.

Several researchers^(52,53) examined the natural course of disc displacement and assessed its relationship with TMD signs and symptoms with the use of subjective assessment of TMJ MRI. Whether this method can precisely estimate the severity of disc displacement is subject to debate. The relative position of the disc can be influenced by the depth of the fossa, the slope of the articular eminence, inclination of the head of the condyle and ascending ramus of the mandible⁽⁵⁵⁾. Therefore, quantitative analysis of MRI disc displacements has been suggested in lieu of subjective evaluation⁽⁶⁵⁻⁵⁸⁾. To date, there is no published study on this subject in adolescents. This study aims to examine predictive value of quantitative MRI disc displacement for the changes of TMD signs and symptoms in a pre-orthodontic adolescent patient population.

1.3 RESEARCH QUESTION

Are the changes in TMD signs and symptoms over time related to baseline MRI disc displacement?

1.4 NULL HYPOTHESIS

The changes in TMD signs and symptoms over time are not related to baseline MRI disc displacement.

1.5 LITERATURE REVIEW

1.5.1 TMJ ANATOMY

Temporomandibular joint is the articulation formed by the mandibular condyle with the glenoid fossa and articular eminence of the temporal bone. The glenoid fossa is formed by the squamous portion superiorly and the tympanic portion of the temporal bone posteriorly. The articular eminence emanates from the inferior surface of the zygomatic process of the temporal bone. Interposed between the bony structures is the articular disc. The condule is the part of the mandible which approximates the under-surface of the disc. The part of the temporal bone which approximates the upper surface of the disk is the glenoid (or mandibular) fossa. The articular disc is biconcave with a thin intermediate zone, a thick anterior band and a thicker posterior band. The disc-condyle relationship of the TMJ at maximum inter-occlusal position is considered optimal if the posterior band of the articular disc is directly above the mandibular condyle (i.e. 12 o'clock position) and the intermediate zone is interposed between the head of the mandibular condyle and the posterior slope of the articular eminence of the temporal bone⁽⁵⁹⁻⁶¹⁾.

1.5.2 OSSEOUS TMJ ARTICULAR TISSUES

The osseous articular surfaces of the TMJ are covered by a layer of fibrocartilage⁽⁶²⁾ which contains few chondrocyte-like and fibroblast-like

cells which are responsible for extracellular matrix (ECM) formation and degradation⁽⁶³⁾. The ECM contains water, collagen, proteoglycans, structural glycoproteins, and small amounts of lipid and inorganic components⁽⁶⁴⁾. The collagen network provides tensile strength and the proteoglycans provide compressive properties to the articular cartilage^(65,66). The fibrocartilage of the condyle and articular eminence is aneural and avascular. Thus, pain is not perceived directly from these tissues. Nourishment is provided by the synovial fluid which bathes and rinses the articular surfaces⁽⁶⁷⁾. Maintenance of the fibrocartilage layer via continuous turn-over and replacement is essential for function and health of the TMJ throughout life.

1.5.3 TMJ ARTICULAR DISC

The articular disc is biconcave avascular fibrous dense collagenous connective tissue, with little capacity for repair. It is attached to the medial and lateral poles of the condyle, thereby, divides the joint cavity into upper and lower compartments and absorbs the biomechanical stresses associated with jaw movements^(68,69). The condyle closely engages the posterior surface of the articular eminence with the intermediate zone of the disc interposed when the teeth are in contact⁽²²⁾. The mandibular condyle rotates in the lower joint space beneath the disc and translates in the upper joint space along the temporal fossa and eminence during opening jaw movement through. The TMJ is thus referred to as a

ginglymoarthrodial joint. These movements are carried out by the muscles of mastication and are controlled by the 5th cranial nerve. The temporalis, medial pterygoid and masseter facilitate jaw-closing movement while the lateral pterygoid and suprahyoid muscles, the opening movement. The lateral pterygoid muscle and part of the fibers of the masseter and medial pterygoid muscles aid in the anterior translation of the mandible.

1.5.4 PATHOGENESIS OF DISC DISPLACEMENT

Disc displacement may result from overextension of the jaw during intubation procedures⁽⁷⁰⁾, wide opening of the mouth (yawning) ⁽⁷¹⁾, third molar extraction and long dental appointment. These events potentially lead to elongation of discal ligaments and consequently, disc displacement.

The most common etiological factor of disc displacement is trauma. There are two types of trauma: macro or micro-trauma. Macro-trauma involves a direct soft tissue overload while the latter represents repetitive cumulative trauma to the bone and soft tissues. A direct blow to the chin when the teeth are separated is a type of macro-trauma which displaces the condyle from the glenoid fossa and causes elongation of discal ligaments and disc displacement.⁽⁶⁷⁾.

Clenching and/or bruxing is a repetitive and extended type of microtrauma which excessively loads the articular cartilage and exhausts its capacity to maintain and regenerate. Clenching produces intra-articular pressure in the TMJ up to >40 mm Hg, which exceeds normal joint capillary perfusion pressure⁽⁷²⁾. Consequently, blood flow is transiently disrupted, resulting in tissue hypoxia⁽⁷³⁾. When the inter-articular pressure is returned to normal, there is a reperfusion phase. It is theorized that during this phase, free radicals are released into the synovial fluid which rapidly break down the hyaluronic acid that protects the phospholipids that line the joint surfaces and provide lubrication^(74,75). When the phospholipids are lost, the articular surfaces no longer slide smoothly leading to sticking and breakdown of the articular tissues which eventually lead to disc displacement⁽⁷⁶⁾. With loss of normal repair, tissue degradation occurs with articular tissue fibrillation, loss of tissue compessiveness, loss of proteoglycans and formation of micro-adhesion^(77,78).

Another type of micro-trauma results from mandibular orthopedic instability. Mandibular orthopedic instability exists when the intercuspal position of the teeth is not in harmony with the musculoskeletally stable position of the condyles⁽²²⁾ when the elevator muscles loads the TMJ. During mandibular loading, unusual movement between the disc and condyle occurs if the condyle is not in stable relationship with the disc and fossa. This movement is often a translatory shift between disc and condyle

and can lead to elongation of the discal ligaments, thinning of the disc and consequent disc displacement⁽⁶⁷⁾.

1.5.5 DIAGNOSIS OF DISC DISPLACEMENT 1.5.5.1 RADIOGRAPHIC DIAGNOSIS

Arthrography and magnetic resonance imaging (MRI) have been utilized to determine the presence or absence of disc displacement. Arthrography has a high diagnostic value for abnormal disc positions but it is an invasive procedure. Compared with MRI, it has lower inter-observer agreement in identifying anterior disc displacement⁽⁷⁹⁾. On the other hand, the diagnostic accuracy of MRI acquired from imaging fresh autopsy material using oblique sagittal and oblique coronal sections is 95%⁽⁸⁰⁾. It has high sensitivity specificity diagnosis of disc-condyle and for the malrelationship⁽⁸¹⁻⁸³⁾. Therefore, MRI has been considered as the gold standard for the diagnosis of disc displacement of the TMJ. It can provide essential information about the position⁽⁸⁴⁻⁸⁶⁾, signal intensity^(86,87), morphology^(87,88) and structure of the disc^(85,88). It is non-invasive, painless, and free of ionizing radiation. However, this procedure is uncomfortable for patients who are obese and claustrophobic or for those who cannot stay motionless during the procedure. It is contraindicated in patients who have pacemakers, intracranial vascular clips, and metal particles in their eyes or other vital structures.

1.5.5.2 CLINICAL DIAGNOSIS

Although MRI is an excellent tool for the diagnosis of TMJ disc displacement, it is expensive and time consuming. Thus, clinical examination and patient's history are often utilized to establish the working diagnosis^(89,90). The guality and guantity of mandibular opening and closing as well as the presence of mouth opening deviation and deflection are assessed. The joints are assessed by digital palpation or with stethoscope to determine the presence of joint sounds. Joints with reciprocal clicking show increased probability of disc displacement with reduction⁽⁴⁰⁾. However, an arthrographic study by Rohlin et al⁽⁹¹⁾ it was revealed that anterior displacement with reduction may exist without joint noises. Tasaki et al⁽⁹²⁾ examined 57 symptom-free volunteers with the use of TMJ MRI and reported that nearly one third of the volunteers had disc displacement in one or both joints. These studies suggest that disc displacement is not always associated with TMD signs and symptoms. Disc displacement alone is therefore not the only factor in the development of TMJ pain and dysfunction. Westesson and Brooks⁽⁹³⁾ indicated that the prevalence of magnetic resonance evidence of joint effusion is more strongly associated with pain than disc displacement alone.

The accuracy of diagnosing disc displacement by clinical examination alone is 43% - 75%^(89,90). But, when manipulation (force is applied to direct the condyles supero-anteriorly toward the posterior slope of the

eminences during mouth opening and closing movements) and elimination (patient is directed to open and close the mouth at a protruded jaw position) were performed, the diagnostic accuracy of clinical examination was 90%⁽⁹⁴⁾. However, neither the degree of displacement nor the degree of deformation of the disc could be disclosed by clinical examination alone⁽⁴⁰⁾. This information can only be obtained with diagnostic imaging. Therefore, if a patient's care relies on information that is beyond that which can be gained from a clinical assessment, TMJ imaging like MRI should be utilized⁽⁹⁵⁾. The decision to image is made after considering the patient's history, clinical findings, cost of the examination, and results of prior examinations, treatment planning and expected outcome⁽⁹⁶⁾.

1.5.6 SIGNS & SYMPTOMS OF DISC DISPLACEMENT

A displaced disc alters the normal function of the TMJ⁽²²⁾. Disc displacement with reduction can produce clicking during opening as well as closing of the mouth (reciprocal click)⁽³⁾. Mandibular deviation on mouth opening may occur⁽⁶⁰⁾ secondary to disc reduction and associated ipsilateral muscle adaptive activity. Isberg et al⁽⁹⁷⁾ stated that electromyographic activity of the temporalis and masseter muscles occurred when the condyle slid over the posterior band of the disc and could be interpreted as arthrokinetic reflex. Disappearance of clicking, followed by an onset of limited mouth opening and mandibular deflection may indicate a progression of anterior disc displacement with reduction to

disc displacement without reduction⁽³⁾. Anterior disc displacement without reduction may be associated with ipsilateral masseter and temporalis muscle spasm which may hinder condylar movement⁽⁹⁷⁾. Disc displacement with or without reduction may not always be accompanied by pain⁽²²⁾. Joint clicking, joint pain and masticatory muscle pain are common in adolescent population^(37,98-101).

Based on 17 epidemiological studies, the average adult prevalence of TMD with at least one symptom was 41% and with at least one clinical sign presentation was 56%⁽²²⁾. Solberg et al⁽¹⁰²⁾ examined 739 university students (aged 18 to 25) and found that 75% of the students had one or more TMD signs, 10% of the total group had symptoms severe enough to request treatment but only 5% were found to have severe symptoms requiring treatment. The prevalence of TMD in an adult Asian population according to subtypes was 31.4% for muscle disorders, 15.1% and 15.7% for left and right disc displacement respectively, and 12.6% and 13.0% for left and right joint degenerative conditions respectively⁽¹⁰³⁾. This study indicated that muscle disorders were the most prevalent type of TMD. This finding is consistent with similar Swedish and American studies⁽¹⁰⁴⁾.

16

1.5.7 MALOCCLUSION & TMD SIGNS AND SYMPTOMS

The association between occlusal characteristics and signs and symptoms of TMJ dysfunction have been analyzed in children and young adults^(36,101,105,106). Riolo et al⁽¹⁰⁵⁾ reported that patients with excessive or negative overjet were more likely to have joint tenderness and patients with cusp to cusp or a Class II molar relationships were more likely to have joint and muscle tenderness⁽¹⁰⁵⁾. TMJ clicking was positively correlated with dental wear and unilateral contact in the retruded contact position but was most influenced by age and sex⁽³⁶⁾ (i.e., TMJ clicking increased with age and more prevalent in girls than in boys). Based on cross-sectional data obtained from 1,342 subjects 6 to 17 years of age, Riolo et al⁽¹⁰⁵⁾ showed that joint sounds were positively associated with Class II molar relationship in the 6 to 8 and 15 to 17-year age groups. In contrast, Keeling et al⁽¹⁰¹⁾ using data obtained from 3428 grade school children, showed that the prevalence of joint sounds was not associated with age, gender, or molar class. The seeming contradictory may be due to the multifactorial etiology of disc displacement. Nevertheless, morphologic malocclusion such as Class II and Class III occlusion, anterior open-bite, and cross-bite, when associated with occlusal interference, may create a predisposition to mandibular dysfunction⁽³⁶⁾.

17

18 1.5.8 ORTHODONTICS & TMD SIGNS & SYMPTOMS

Some studies report that adolescents who received orthodontic treatment had less signs and symptoms of TMD than those who did not have the treatment⁽¹⁰⁷⁾. It is claimed that if malocclusion is corrected to support normal jaw function, TMD symptoms can be treated⁽¹⁰⁸⁾. While there are clinicians who presented with good treatment results⁽¹⁰⁹⁻¹¹¹⁾, some argued that orthodontic treatment can actually increase the risk for developing TMD^(112,113). It was hypothesized that the occlusal scheme brought about by premolar extraction and maxillary incisors retraction lead to posterior displacement of the condyle, thus resulting in internal derangement of the TMJ⁽¹¹⁴⁻¹¹⁶⁾. This theory was invalidated by showing eccentric condylar positions in many asymptomatic patients^(117,118). Subsequent studies showed no significant differences in condylar position before and after orthodontic treatment with premolar extraction⁽¹¹⁹⁻¹²¹⁾.

Opinions on the relationship between orthodontics and TMD continue to differ between those who have emphasized that orthodontic treatment increases the risk for TMD and those who maintain that it may decrease such risk. Controversy exists because of the following reasons: 1) multifactorial nature of TMD; 2) the natural course of TMD is not fully known because epidemiological studies examined mostly cross-sectional data; 3) there is no reliable and valid diagnostic classification system for TMD. A recent meta-analysis examined the literature published from 1966 through September 2000 with regard to the relationship of orthodontics with TMD⁽¹²²⁾. The researchers found 960 related articles but only 38 met inclusion criteria. The selected studies indicate that traditional orthodontic treatment did not increase the prevalence of TMD. The evidence shows no definite link between orthodontics and TMD.

1.6 REFERENCES

1 National Institute of Health. Management of temporomandibular disorders. Bethesda: NIH Technology Assessment Conference, 1996.

2 Von Korff M, Dworkin S F, Le Resche L, Kruger A. An epidemiologic comparison of pain complaints. Pain 1988 Feb; 32: 173-183.

3 Dworkin S F, LeResche L. Research diagnostic criteria for temporomandibular disorders: review, criteria, examinations and specifications, critique. J.Craniomandib.Disord. 1992 Fall; 6: 301-355.

4 Marguelles-Bonnet R E, Carpentier P, Yung J P, Defrennes D, Pharaboz C. Clinical diagnosis compared with findings of magnetic resonance imaging in 242 patients with internal derangement of the TMJ. J.Orofac.Pain 1995 Summer; 9: 244-253.

5 Emshoff R, Innerhofer K, Rudisch A, Bertram S. Relationship between temporomandibular joint pain and magnetic resonance imaging findings of internal derangement. Int.J.Oral Maxillofac.Surg. 2001 Apr; 30: 118-122.

6 Emshoff R, Rudisch A, Innerhofer K, Brandlmaier I, Moschen I, Bertram S. Magnetic resonance imaging findings of internal derangement in temporomandibular joints without a clinical diagnosis of temporomandibular disorder. J.Oral Rehabil. 2002 Jun; 29: 516-522.

7 Dworkin S F, Huggins K H, LeResche L, et al. Epidemiology of signs and symptoms in temporomandibular disorders: clinical signs in cases and controls. J.Am.Dent.Assoc. 1990 Mar; 120: 273-281.

8 Huang G J, LeResche L, Critchlow C W, Martin M D, Drangsholt M T. Risk factors for diagnostic subgroups of painful temporomandibular disorders (TMD). J.Dent.Res. 2002 Apr; 81: 284-288.

9 Simons D G, Travell J G, Simons L S. Myofascial pain and dysfunction: the trigger point manual. Vol 1, upper half of body. . Baltimore (MD): Williams & Wilkins, 1999.

10 Mense S, Simons D G, Russell I J. Muscle pain: understanding its nature, diagnosis, and treatment. . Philadelphia: Lippincott Williams & Wilkins, 2001.

11 Hong C Z, Simons D G. Pathophysiologic and electrophysiologic mechanisms of myofascial trigger points. Arch.Phys.Med.Rehabil. 1998 Jul; 79: 863-872.

12 Fricton J R. Myofascial pain. In Masi A T (ed) Fibromyalgia and myofascial pain syndromes. pp 857-880. London: Bailliere Tindall, 1994.

13 Fricton J R, Kroening R J, Hathaway K M. TMJ and Craniofacial Pain: Diagnosis and Management. 1st ed. Tokyo: Ishiyaku EuroAmerica, Inc., 1988. 14 Simons D G. New views of myofascial trigger points: etiology and diagnosis. Arch.Phys.Med.Rehabil. 2008 Jan; 89: 157-159.

15 Wheeler A H, Aaron G W. Muscle pain due to injury. Curr.Pain Headache Rep. 2001 Oct; 5: 441-446.

16 Hong C Z. Pathophysiology of myofascial trigger point. J.Formos.Med.Assoc. 1996 Feb; 95: 93-104.

17 Hong C Z. Persistence of local twitch response with loss of conduction to and from the spinal cord. Arch.Phys.Med.Rehabil. 1994 Jan; 75: 12-16.

18 Bennett R. Myofascial pain syndromes and their evaluation. Best Pract.Res.Clin.Rheumatol. 2007 Jun; 21: 427-445.

19 Borg-Stein J. Cervical myofascial pain and headache. Curr.Pain Headache Rep. 2002 Aug; 6: 324-330.

20 Borg-Stein J, Simons D G. Focused review: myofascial pain. Arch.Phys.Med.Rehabil. 2002 Mar; 83: S40-7, S48-9.

21 Dijkgraaf L C, de Bont L G, Boering G, Liem R S. Structure of the normal synovial membrane of the temporomandibular joint: a review of the literature. J.Oral Maxillofac.Surg. 1996 Mar; 54: 332-338.

22 Okeson J P. Management of temporomandibular disorders and occlusion. . St. Louis, Missouri: Mosby, Inc., 2003.

23 de Leeuw R, Boering G, Stegenga B, de Bont L G. Radiographic signs of temporomandibular joint osteoarthrosis and internal derangement 30 years after nonsurgical treatment. Oral Surg.Oral Med.Oral Pathol.Oral Radiol.Endod. 1995 Mar; 79: 382-392.

24 Stegenga B, de Bont L G, Boering G. Osteoarthrosis as the cause of craniomandibular pain and dysfunction: a unifying concept. J.Oral Maxillofac.Surg. 1989 Mar; 47: 249-256.

25 Akerman S. Morphologic, radiologic and thermometric assessment of degenerative and inflammatory temporomandibular joint disease. An autopsy and clinical study. Swed.Dent.J.Suppl. 1987; 52: 1-110.

26 Williams J M, Brandt K D. Exercise increases osteophyte formation and diminishes fibrillation following chemically induced articular cartilage injury. J.Anat. 1984 Dec; 139 (Pt 4): 599-611.

27 Rasmussen O C. Longitudinal study of transpharyngeal radiography in temporomandibular arthropathy. Scand.J.Dent.Res. 1980 Jun; 88: 257-268.

28 Kurita H, Uehara S, Sakai H, Kamata T, Kurashina K. Radiographic follow-up of diseased temporomandibular joints. Oral Surg.Oral Med.Oral Pathol.Oral Radiol.Endod. 2005 Oct; 100: 427-432.

29 Laskin D M. Current controversies in surgery of the temporomandibular joint. In Laskin D M (ed) Etiology and pathogenesis of internal

derangement of the temporomandibular joint. Oral and Maxillofacial Surgery Clinics of North America. pp 215-222. Philadelphia: WB Saunders, 1994.

30 Adams J C, Hamblen D L. Outline of Orthopedics. 11th ed. Edinburgh: Churchill Livingstone, 1990.

31 Stegenga B. Osteoarthritis of the temporomandibular joint organ and its relationship to disc displacement. J.Orofac.Pain 2001 Summer; 15: 193-205.

32 Dolwick M F, Katzberg R W, Helms C A, Bales D J. Arthrotomographic evaluation of the temporomandibular joint. J.Oral Surg. 1979 Nov; 37: 793-799.

33 Katzberg R W, Dolwick M F, Helms C A, Hopens T, Bales D J, Coggs G C. Arthrotomography of the temporomandibular joint. AJR Am.J.Roentgenol. 1980 May; 134: 995-1003.

34 Westesson P L. Double-contrast arthrotomography of the temporomandibular joint: introduction of an arthrographic technique for visualization of the disc and articular surfaces. J.Oral Maxillofac.Surg. 1983 Mar; 41: 163-172.

35 Bronstein S L, Tomasetti B J, Ryan D E. Internal derangements of the temporomandibular joint: correlation of arthrography with surgical findings. J.Oral Surg. 1981 Aug; 39: 572-584.

36 Egermark-Eriksson I, Ingervall B, Carlsson G E. The dependence of mandibular dysfunction in children on functional and morphologic malocclusion. Am.J.Orthod. 1983 Mar; 83: 187-194.

37 Geering-Gaerny M, Rakosi T. Initial symptoms of temporomandibular joint dysfunction in children aged 8-14. SSO Schweiz.Monatsschr.Zahnheilkd. 1971 Aug; 81: 691-712.

38 Ribeiro R F, Tallents R H, Katzberg R W, et al. The prevalence of disc displacement in symptomatic and asymptomatic volunteers aged 6 to 25 years. J.Orofac.Pain 1997 Winter; 11: 37-47.

39 Nebbe B, Major P W. Prevalence of TMJ disc displacement in a preorthodontic adolescent sample. Angle Orthod. 2000 Dec; 70: 454-463.

40 Eriksson L, Westesson P L, Rohlin M. Temporomandibular joint sounds in patients with disc displacement. Int.J.Oral Surg. 1985 Oct; 14: 428-436.

41 Magnusson T. Five-year longitudinal study of signs and symptoms of mandibular dysfunction in adolescents. Cranio 1986 Oct; 4: 338-344.

42 Williamson F H, Sheffield J W,Jr. The treatment of internal derangement of the temporomandibular joint: a survey of 300 cases. Cranio 1987 Apr; 5: 119-124.

43 Wilkes C H. Arthrography of the temporomandibular joint in patients with the TMJ pain-dysfunction syndrome. Minn.Med. 1978 Nov; 61: 645-652.

44 Dolwick M F, Katzberg R W, Helms C A. Internal derangements of the temporomandibular joint: fact or fiction? J.Prosthet.Dent. 1983 Mar; 49: 415-418.

45 Kaplan A. Natural history of internal derangement of the temporomandibular joint. In Thomas M, Bronstein S (eds) *Arthroscopy of the temporomandibular joint*. pp 70-74. Philadelphia: WB Saunders, 1991.

46 Heffez L. Surgery for internal derangement of the temporomandibular joint. In Peters L, Indresano T, Marciani R, Roser S (eds) *Principles of oral and maxillofacial surgery*. pp 1933-1935. Philadelphia: J.B. Lippincott, 1992.

47 Ireland V E. Problem of "the clicking jaw". Dent.Dig. 1951 Dec; 57: 549-554.

48 Topazian R G. Comparison of gap and interposition arthroplasty in the treatment of temporomandibular joint ankylosis. J.Oral Surg. 1966 Sep; 24: 405-409.

49 Laskin D M. Role of the meniscus in the etiology of posttraumatic temporomandibular joint ankylosis. Int.J.Oral Surg. 1978 Aug; 7: 340-345.

50 Glineburg R W, Laskin D M, Blaustein D I. The effects of immobilization on the primate temporomandibular joint: a histologic and histochemical study. J.Oral Maxillofac.Surg. 1982 Jan; 40: 3-8. 51 de Leeuw R, Boering G, Stegenga B, de Bont L G. Clinical signs of TMJ osteoarthrosis and internal derangement 30 years after nonsurgical treatment. J.Orofac.Pain 1994 Winter; 8: 18-24.

52 Kurita K, Westesson P L, Yuasa H, Toyama M, Machida J, Ogi N. Natural course of untreated symptomatic temporomandibular joint disc displacement without reduction. J.Dent.Res. 1998 Feb; 77: 361-365.

53 Sato S, Goto S, Nasu F, Motegi K. Natural course of disc displacement with reduction of the temporomandibular joint: changes in clinical signs and symptoms. J.Oral Maxillofac.Surg. 2003 Jan; 61: 32-34.

54 Greene C S. The etiology of temporomandibular disorders: implications for treatment. J.Orofac.Pain 2001 Spring; 15: 93-105; discussion 106-16.

55 Nebbe B, Major P W, Prasad N G, Hatcher D. Quantitative assessment of temporomandibular joint disk status. Oral Surg.Oral Med.Oral Pathol.Oral Radiol.Endod. 1998 May; 85: 598-607.

56 Drace J E, Enzmann D R. Defining the normal temporomandibular joint: closed-, partially open-, and open-mouth MR imaging of asymptomatic subjects. Radiology 1990 Oct; 177: 67-71.

57 Sutton D I, Sadowsky P L, Bernreuter W K, McCutcheon M J, Lakshminarayanan A V. Temporomandibular joint sounds and condyle/disk relations on magnetic resonance images. Am.J.Orthod.Dentofacial Orthop. 1992 Jan; 101: 70-78. 58 Silverstein R, Dunn S, Binder R, Maganzini A. MRI assessment of the normal temporomandibular joint with the use of projective geometry. Oral Surg.Oral Med.Oral Pathol. 1994 May; 77: 523-530.

59 Katzberg R W. Temporomandibular joint imaging. Radiology 1989 Feb; 170: 297-307.

60 Katzberg R W. Temporomandibular joint imaging. Anesth.Prog. 1990 Mar-Jun; 37: 121-126.

61 Brooks S L, Westesson P L. Temporomandibular joint: value of coronal MR images. Radiology 1993 Aug; 188: 317-321.

62 Wright D M, Moffett B C, Jr. The postnatal development of the human temporomandibular joint. Am. J. Anat. 1974 Oct; 141: 235-249.

63 Mills D K, Daniel J C, Scapino R. Histological features and in-vitro proteoglycan synthesis in the rabbit craniomandibular joint disc. Arch.Oral Biol. 1988; 33: 195-202.

64 Dijkgraaf L C, de Bont L G, Boering G, Liem R S. Normal cartilage structure, biochemistry, and metabolism: a review of the literature. J.Oral Maxillofac.Surg. 1995 Aug; 53: 924-929.

65 Maroudas A. Physicochemical properties of articular cartilage. In Freeman M (ed) Adult Articular Cartilage. 2nd ed. pp 215-290. London: Pitman Medical, 1979.

66 Israel H A, Saed-Nejad F, Ratcliffe A. Early diagnosis of osteoarthrosis of the temporomandibular joint: correlation between arthroscopic diagnosis and keratan sulfate levels in the synovial fluid. J.Oral Maxillofac.Surg. 1991 Jul; 49: 708-11; discussion 712.

67 Okeson J P. Bell's orofacial pains: The clinical management of orofacial pain. 6th ed, pp 567. New Malden, Surrey, UK: Quintessence Publishing Co. Ltd, 2005.

68 Williams P L, Warwick R. Gray's Anatomy. . Edinburgh: Churchill Livingstone, 1980.

69 Scapino R P, Canham P B, Finlay H M, Mills D K. The behaviour of collagen fibres in stress relaxation and stress distribution in the jaw-joint disc of rabbits. Arch.Oral Biol. 1996 Nov; 41: 1039-1052.

70 Knibbe M A, Carter J B, Frokjer G M. Postanesthetic temporomandibular joint dysfunction. Anesth.Prog. 1989 Jan-Feb; 36: 21-25.

71 Harkins S J, Marteney J L. Extrinsic trauma: a significant precipitating factor in temporomandibular dysfunction. J.Prosthet.Dent. 1985 Aug; 54: 271-272.

72 Nitzan D W. Intraarticular pressure in the functioning human temporomandibular joint and its alteration by uniform elevation of the

occlusal plane. J.Oral Maxillofac.Surg. 1994 Jul; 52: 671-9; discussion 679-80.

73 Mapp P I, Grootveld M C, Blake D R. Hypoxia, oxidative stress and rheumatoid arthritis. Br.Med.Bull. 1995 Apr; 51: 419-436.

74 Zardeneta G, Milam S B, Schmitz J P. Iron-dependent generation of free radicals: plausible mechanisms in the progressive deterioration of the temporomandibular joint. J.Oral Maxillofac.Surg. 2000 Mar; 58: 302-8; discussion 309.

75 Nitzan D W, Nitzan U, Dan P, Yedgar S. The role of hyaluronic acid in protecting surface-active phospholipids from lysis by exogenous phospholipase A(2). Rheumatology (Oxford) 2001 Mar; 40: 336-340.

76 Nitzan D W. The process of lubrication impairment and its involvement in temporomandibular joint disc displacement: a theoretical concept. J.Oral Maxillofac.Surg. 2001 Jan; 59: 36-45.

77 Axelsson S, Holmlund A, Hjerpe A. Glycosaminoglycans in normal and osteoarthrotic human temporomandibular joint disks. Acta Odontol.Scand. 1992 Apr; 50: 113-119.

78 Nickel J C, McLachlan K R. In vitro measurement of the frictional properties of the temporomandibular joint disc. Arch.Oral Biol. 1994 Apr; 39: 323-331.

79 Liedberg J, Panmekiate S, Petersson A, Rohlin M. Evidence-based evaluation of three imaging methods for the temporomandibular disc. Dentomaxillofac.Radiol. 1996 Nov; 25: 234-241.

80 Cirbus M T, Smilack M S, Beltran J, Simon D C. Magnetic resonance imaging in confirming internal derangement of the temporomandibular joint. J.Prosthet.Dent. 1987 Apr; 57: 488-494.

81 Westesson P L, Katzberg R W, Tallents R H, Sanchez-Woodworth R E, Svensson S A. CT and MR of the temporomandibular joint: comparison with autopsy specimens. AJR Am.J.Roentgenol. 1987 Jun; 148: 1165-1171.

82 Westesson P L, Katzberg R W, Tallents R H, Sanchez-Woodworth R E, Svensson S A, Espeland M A. Temporomandibular joint: comparison of MR images with cryosectional anatomy. Radiology 1987 Jul; 164: 59-64.

83 Tasaki M M, Westesson P L. Temporomandibular joint: diagnostic accuracy with sagittal and coronal MR imaging. Radiology 1993 Mar; 186: 723-729.

84 Solberg W K, Hansson T L, Nordstrom B. The temporomandibular joint in young adults at autopsy: a morphologic classification and evaluation. J.Oral Rehabil. 1985 Jul; 12: 303-321.

85 Milano V, Desiate A, Bellino R, Garofalo T. Magnetic resonance imaging of temporomandibular disorders: classification, prevalence and

interpretation of disc displacement and deformation. Dentomaxillofac.Radiol. 2000 Nov; 29: 352-361.

86 Aoyama S, Kino K, Amagasa T, et al. Clinical and magnetic resonance imaging study of unilateral sideways disc displacements of the temporomandibular joint. J.Med.Dent.Sci. 2002 Sep; 49: 89-94.

87 Taskaya-Yilmaz N, Ogutcen-Toller M. Magnetic resonance imaging evaluation of temporomandibular joint disc deformities in relation to type of disc displacement. J.Oral Maxillofac.Surg. 2001 Aug; 59: 860-5; discussion 865-6.

88 Katzberg R W, Schenck J, Roberts D, et al. Magnetic resonance imaging of the temporomandibular joint meniscus. Oral Surg.Oral Med.Oral Pathol. 1985 Apr; 59: 332-335.

89 Schiffman E, Anderson G, Fricton J, Burton K, Schellhas K. Diagnostic criteria for intraarticular T.M. disorders. Community Dent.Oral Epidemiol. 1989 Oct; 17: 252-257.

90 Roberts C, Katzberg R W, Tallents R H, Espeland M A, Handelman S L. The clinical predictability of internal derangements of the temporomandibular joint. Oral Surg.Oral Med.Oral Pathol. 1991 Apr; 71: 412-414.

91 Rohlin M, Westesson P L, Eriksson L. The correlation of temporomandibular joint sounds with joint morphology in fifty-five autopsy specimens. J.Oral Maxillofac.Surg. 1985 Mar; 43: 194-200.

92 Tasaki M M, Westesson P L, Isberg A M, Ren Y F, Tallents R H. Classification and prevalence of temporomandibular joint disk displacement in patients and symptom-free volunteers. Am.J.Orthod.Dentofacial Orthop. 1996 Mar; 109: 249-262.

93 Westesson P L, Brooks S L. Temporomandibular joint: relationship between MR evidence of effusion and the presence of pain and disk displacement. AJR Am.J.Roentgenol. 1992 Sep; 159: 559-563.

94 Yatani H, Sonoyama W, Kuboki T, Matsuka Y, Orsini M G, Yamashita A. The validity of clinical examination for diagnosing anterior disk displacement with reduction. Oral Surg.Oral Med.Oral Pathol.Oral Radiol.Endod. 1998 Jun; 85: 647-653.

95 Recommendations in radiographic practices: an update, 1988. Council on Dental Materials, Instruments, and Equipment. J.Am.Dent.Assoc. 1989 Jan; 118: 115-117.

96 Brooks S L, Brand J W, Gibbs S J, et al. Imaging of the temporomandibular joint: a position paper of the American Academy of Oral and Maxillofacial Radiology. Oral Surg.Oral Med.Oral Pathol.Oral Radiol.Endod. 1997 May; 83: 609-618.

97 Isberg A, Widmalm S E, Ivarsson R. Clinical, radiographic, and electromyographic study of patients with internal derangement of the temporomandibular joint. Am.J.Orthod. 1985 Dec; 88: 453-460.

98 Williamson E H. Temporomandibular dysfunction in pretreatment adolescent patients. Am.J.Orthod. 1977 Oct; 72: 429-433.

99 Egermark-Eriksson I, Carlsson G E, Ingervall B. Prevalence of mandibular dysfunction and orofacial parafunction in 7-, 11- and 15-year-old Swedish children. Eur.J.Orthod. 1981; 3: 163-172.

100 Mintz S S. Craniomandibular dysfunction in children and adolescents: a review. Cranio 1993 Jul; 11: 224-231.

101 Keeling S D, McGorray S, Wheeler T T, King G J. Risk factors associated with temporomandibular joint sounds in children 6 to 12 years of age. Am.J.Orthod.Dentofacial Orthop. 1994 Mar; 105: 279-287.

102 Solberg W K, Woo M W, Houston J B. Prevalence of mandibular dysfunction in young adults. J.Am.Dent.Assoc. 1979 Jan; 98: 25-34.

103 Yap A U, Dworkin S F, Chua E K, List T, Tan K B, Tan H H. Prevalence of temporomandibular disorder subtypes, psychologic distress, and psychosocial dysfunction in Asian patients. J.Orofac.Pain 2003 Winter; 17: 21-28.

104 Plesh O, Sinisi S E, Crawford P B, Gansky S A. Diagnoses based on the Research Diagnostic Criteria for Temporomandibular Disorders in a biracial population of young women. J.Orofac.Pain 2005 Winter; 19: 65-75.

105 Riolo M L, Brandt D, TenHave T R. Associations between occlusal characteristics and signs and symptoms of TMJ dysfunction in children and young adults. Am.J.Orthod.Dentofacial Orthop. 1987 Dec; 92: 467-477.

106 Sonnesen L, Bakke M, Solow B. Malocclusion traits and symptoms and signs of temporomandibular disorders in children with severe malocclusion. Eur.J.Orthod. 1998 Oct; 20: 543-559.

107 Egermark I, Thilander B. Craniomandibular disorders with special reference to orthodontic treatment: an evaluation from childhood to adulthood. Am.J.Orthod.Dentofacial Orthop. 1992 Jan; 101: 28-34.

108 Aubrey R B. Occlusal objectives in orthodontic treatment. Am.J.Orthod. 1978 Aug; 74: 162-175.

109 Sadowsky C, Polson A M. Temporomandibular disorders and functional occlusion after orthodontic treatment: results of two long-term studies. Am.J.Orthod. 1984 Nov; 86: 386-390.

110 Yokoe Y. Orthodontic treatment for the patients with TMJ internal derangement with clicking. Journal of Japanese Society for TMJ 1992; 370-381.

111 Tanaka E, Tanne K, Kikuchi K, Takeuchi S, Sakuda M. Two orthodontic treatment cases for occlusal reconstruction after splint therapy. Journal of Japanese Society for TMJ 1994; 405-418.

112 Wyatt W E. Preventing adverse effects on the temporomandibular joint through orthodontic treatment. Am.J.Orthod.Dentofacial Orthop. 1987 Jun; 91: 493-499.

113 Nielsen L, Melsen B, Terp S. TMJ function and the effects on the masticatory system on 14-16-year-old Danish children in relation to orthodontic treatment. Eur.J.Orthod. 1990 Aug; 12: 254-262.

114 Bowbeer G R. Saving the face and the TMJ. Funct.Orthod. 1985 Sep-Oct; 2: 32-44.

115 Spahl T J. Problems faced by fixed & functional schools of thought in pursuit of orthodontic excellence. Funct.Orthod. 1988 Mar-Apr; 5: 28-31, 33-4.

116 Bowbeer G R. The seventh key to facial beauty and TMJ health. 2. Proper condylar position. Funct.Orthod. 1990 Mar-Apr; 7: 4-14, 16-8, 20-1 passim.

117 Blaschke D D, Blaschke T J. Normal TMJ bony relationships in centric occlusion. J.Dent.Res. 1981 Feb; 60: 98-104.

118 Pullinger A G, Hollender L, Solberg W K, Petersson A. A tomographic study of mandibular condyle position in an asymptomatic population. J.Prosthet.Dent. 1985 May; 53: 706-713.

119 Gianelly A A, Hughes H M, Wohlgemuth P, Gildea G. Condylar position and extraction treatment. Am.J.Orthod.Dentofacial Orthop. 1988 Mar; 93: 201-205.

120 Gianelly A A, Cozzani M, Boffa J. Condylar position and maxillary first premolar extraction. Am.J.Orthod.Dentofacial Orthop. 1991 May; 99: 473-476.

121 Major P, Kamelchuk L, Nebbe B, Petrikowski G, Glover K. Condyle displacement associated with premolar extraction and nonextraction orthodontic treatment of Class I malocclusion. Am.J.Orthod.Dentofacial Orthop. 1997 Oct; 112: 435-440.

122 Kim M R, Graber T M, Viana M A. Orthodontics and temporomandibular disorder: a meta-analysis. Am.J.Orthod.Dentofacial Orthop. 2002 May; 121: 438-446.

CHAPTER 2

Predictive Value of Magnetic Resonance Imaging of Disc Displacement for Temporomandibular Disorder Signs and Symptoms in a Pre-orthodontic Adolescent Patient Population

2.1 INTRODUCTION

Disruption of the condyle-disc relationship can lead to disc displacement of the TMJ which has been classified into disc displacement with reduction (DDWR) and disc displacement without reduction (DDWOR). DDWR occurs when the mandibular condyle moves over the posterior border and onto the intermediate zone of the displaced articular disc during mouth opening⁽¹⁾. Joints with a reciprocal or mouth opening/closing click are more consistently correlated clinically with DDWR⁽²⁾. DDWOR occurs when the condyle does not assume a normal relationship with the disc during mouth opening⁽¹⁾. This condition may be associated with a limitation of mouth opening and/or joint pain. Disc displacement without a "click" or crepitation may also be associated with DDWOR⁽²⁾. It is possible that the condyle can translate normally and does not produce signs such as limited opening or clicking on mouth opening. However, this type of disc displacement may also be associated with episodic catching on mouth movement or decreased mouth opening.

In the past, clinicians believed that disc displacement and TMD pain have causal relationship. Hence, disc displacement was generally treated by repositioning the disc to a normal position via surgery⁽³⁾ or with anterior repositioning splints (ARS)^(4,5). Short-term follow-up studies showed that these procedures were effective⁽⁶⁻⁸⁾. Moloney and Howard⁽⁷⁾ treated 241 patients who had disc displacement with reduction using an anterior

repositioning splint worn 24 hours a day over a four month period and showed 70% of the patients experienced elimination of the click and associated pain. The findings supported the belief that recapturing the disc to normal position must be an essential part of the treatment. However, disc repositioning procedures have been associated with bite changes requiring comprehensive and invasive dental treatment including orthodontics and/or prosthodontics. These procedures, however, have a high degree of relapse⁽⁹⁾. In addition, it appeared that ARS did not recapture the disc or decompress the joint structures when investigated with TMJ imaging⁽¹⁰⁾. Manco and Messing⁽¹¹⁾ utilizing computed tomography revealed that 41.8% of the patients did not have disc recapture. Manzione et al⁽¹²⁾ found that 46% of the subjects still had disc displacement despite employing arthrographically guided splint therapy to reposition the TMJ articular disc. A study of Kirk⁽¹³⁾, using MRI found only 11.1% of disc recapture with the appliance in place. It was concluded that the concept of "disc capture" is only a clinical term, and that the perceived decrease in joint noises following splint insertion may be due to increased joint space allowing improved condylar translation beyond disc surface irregularities and positional abnormalities.

Because disc displacement occurs frequently in non-patient populations^(14,15), and its signs and symptoms generally improve over time with little to no therapy^(16,17), invasive disc repositioning interventions

appear to be unnecessary in most cases. Reversible and conservative therapies which do not involve disc repositioning techniques are found to obtain symptom improvement^(9,18,19) and are now supported. In view of the natural and longitudinal fluctuations of TMJ internal derangement, when there is a demand for treatment, the National Institute of Health (NIH)⁽²⁰⁾ proposed that reversible treatment should be employed as first line treatment. For example, an anterior repositioning splint can be used to prevent the condyle from articulating on the highly vascularized and well innervated retrodiscal tissues during an acute phase of internal derangement. During the forward position of the mandible, the retrodiscal tissues undergo adaptive and reparative changes^(21,22) resulting in a fibrosis of the connective tissues that can be loaded without pain⁽²³⁾. The patient is weaned off the anterior repositioning splint to prevent irreversible bite changes⁽²³⁾ and the mandible allowed to return to its normal position in the fossa (musculoskeletal stable position). If bruxism is evident, the patient is maintained with a stabilization appliance for sleep time use⁽²³⁾. In the rare circumstance that a patient has persistent, nonremitting signs and symptoms, a stepwise approach and more non-reversible approach may be required⁽²⁰⁾.

It remains controversial whether TMJ disc displacement will predispose and/or contribute to TMJ-related pain and dysfunction⁽²⁴⁾. Although disc displacement is not always accompanied by pain⁽¹⁾, it may progress and become symptomatic with time. Therefore, the ability to predict the changes and progression of signs and symptoms associated with TMJ disc displacement is valuable clinical information.

The relationship of the natural course of disc displacement of the TMJ and TMD signs and symptoms has been mostly studied by subjective evaluation of TMJ MRI^(16,17). However precise localization of the disc is not possible with mere subjective evaluation of TMJ MRI⁽²⁵⁾. Nebbe et al⁽²⁶⁾ noted that subjective MRI evaluation can be influenced by contiguous TMJ structures such as the glenoid fossa, articular eminence, head of the condyle and ascending ramus of the mandible. Therefore, quantitative assessment of MRI disc displacement was suggested in lieu of subjective evaluation⁽²⁵⁻²⁸⁾. To date there are no studies that have assessed the association between quantitative MRI disc displacement in adolescent and changes of TMD signs and symptoms over time. The objective of this retrospective study was to examine the predictive value of MRI disc displacement for the changes of TMD signs and symptoms over 3 to 4-year interval.

2.2 MATERIALS AND METHODS

2.2.1 SUBJECTS

The scheme for subject selection for this study is presented in Figure 2.0. Subjects in this study were part of the original sample of Dr. Brian Nebbe's (BN) PhD thesis at the University of Alberta, Edmonton, Alberta, Canada. The original samples were recruited among individuals who were seeking orthodontic treatment in either a private orthodontic clinic in Edmonton or the post-graduate orthodontic program at the University of Alberta. Individuals with a history of juvenile rheumatoid arthritis, whiplash injury or previous TMD treatment and/or orthodontic treatment were excluded. This resulted in a study sample which consisted of 194 adolescent subjects with and without clinically detectable TMJ signs and symptoms (capsular pain; joint sounds; masticatory muscle tenderness; limited mandibular range of motion; deviation on opening). Baseline TMJ MRI was taken and clinical examinations were performed for these subjects with the approval from the Joint Dentistry/Pharmacy Human Ethics Committee. Of these subjects, 160 had baseline TMJ MRI as well as initial (T1) clinical records of TMD signs and symptoms. However, 20 subjects were found to have incomplete T1 records. From the remaining 140 subjects, 55 subjects had complete records of both T1 and T2 TMD signs and symptoms. Thirtyeight (69.1%) were females and seventeen (30.9%) were males with a mean age of 12.9 ± 1.6 years (range 7.4-16.6) and born between 1979 and 1988. The mean interval between initial (T1) and follow-up (T2) clinical records was 4.2 ± 0.4 years (range 3.6 - 4.9) for data collected between November 1995 and January 2000. Possible reasons for lost to follow-up between T1 and T2 were: Not able to be contacted at T2; declined participation at T2, inadequate records at T2 and medical issues.

FIGURE 2.0 SUBJECT INCLUSION-EXCLUSION CRITERIA

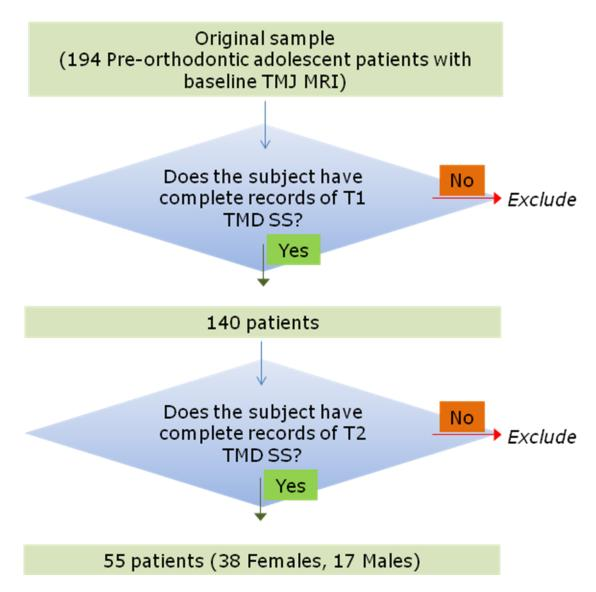

2.2.2 MEASUREMENT OF DISC DISPLACEMENT

Disc displacement (DD) was measured in TMJ MR Images as the total linear distance (in millimeters) between the discal midpoint and the condylar load point parallel to the eminence reference plane. This Eminence Reference Plane of 50 degrees to the Frankfort Horizontal was applied to all traced slices of the TMJ, at a point 10 mm anterior to the maximum height of the glenoid fossa. This measurement scheme by Nebbe et al⁽²⁶⁾ is presented in figure 2.1. For the present study, measurements were conducted independently for right and left TM joints utilizing a central sagittal MRI slice of the disc at baseline. The complete details of quantitative measurement can be obtained from the previous publication of Nebbe et al⁽²⁶⁾.

FIGURE 2.1 MEASUREMENT SCHEME FOR MRI DISC DISPLACEMENT

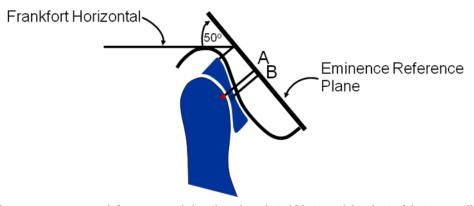

DD was measured from condylar load point (A) to midpoint of intermediate zone (B) along the eminence reference plane. This Eminence Reference Plane of 50 degrees to the Frankfort Horizontal was applied to trace slices of the TMJ, at a point 10 mm anterior to the maximum height of the glenoid fossa. With permission from: Quantitative analysis of temporomandibular joint disk status. Nebbe et al. Oral Surg Oral Med Oral Pathol Oral Radiol Endod 1998:85:598-607

2.2.3 EXAMINATION OF TMD SIGNS & SYMPTOMS

In this study, TMD signs and symptoms were identified independently for right and left TM joints as cervical muscle pain, masticatory muscle pain, joint clicking, joint locking, crepitus, joint pain and limited mandibular movement. Nominal scores (0=absent, 1=present) were assigned to each sign or symptom at T1 and T2⁽²⁶⁾ and presented in Table 2.0. Methods for determining TMD signs and symptoms are described below:

2.2.3.1 Cervical muscle pain (CMP)

The presence or absence of tenderness of the superior, middle, inferior sternocleidomastoid (SCM), upper trapezius, trapezius insertion was determined via bilateral digital palpation. CMP was scored present (1) if one or all these muscles were tender.

2.2.3.2 Masticatory muscle pain (MMP)

The presence or absence of tenderness of temporalis and masseter was determined via bilateral digital palpation. MMP was scored present (1) if one or all these muscles were tender.

2.2.3.3 Joint clicking

TMJ clicking (snapping, popping, or cracking sounds of short duration as differentiated from grating or grinding sounds) was determined via stethoscope during mouth opening and closing and scored as either present (1) or absent (0).

2.2.3.4 Joint locking

History of joint locking (previous or current closed joint lock) was determined through subjective questioning and scored as either present (1) or absent (0).

2.2.3.5 Crepitus

Crepitus (defined as multiple grating or grinding sounds during mouth opening and closing as differentiated from reciprocal or non-reciprocal clicking) was determined using a stethoscope and scored as either present (1) or absent (0).

2.2.3.6 Joint pain

Joint pain (tenderness at the superior, posterior and lateral joint regions) was determined via digital palpation and scored as, either present (1) or absent (0).

2.2.3.7 Limited mandibular movements

Limited mandibular movements (assisted/unassisted vertical mouth opening, right/left lateral excursion and protrusion) were determined by making use of a millimeter ruler, accurate to the nearest 0.5 mm and for the purpose of this study were scored as either present (1) or absent (0). A limited mandibular movement was scored 1 when jaw movement was below a normal range. The normal values according to craniomandibular index by Fricton and Schiffman⁽²⁹⁾ are presented in Table 2.0.

2.2.3.8 Mandibular deviation

Deviation of the jaw on mouth opening was measured from maxillary midline to mandibular midline and scored as either absent (0) or present (1). Deviation greater than 2 mm was scored 1.

TABLE 2.0TMD SS NOMINAL SCORES

| TMD Signs and Symptoms | Method of Examination | Variable |
|---|---------------------------------------|---|
| Cervical Muscle Pain (CMP) Superior SCM Middle SCM Inferior SCM Upper Trapezius Trapezius insertion | Digital Palpation | Tenderness absent (0) Tenderness present (1) |
| Masticatory Muscle Pain (MMP) Masseter Temporalis | Digital Palpation | Tenderness absent (0) Tenderness present (1) |
| Joint pain Superior joint Lateral joint Posterior joint | Digital Palpation | Tenderness absent (0) Tenderness present (1) |
| Joint Clicking Joint Crepitus | Stethoscope | Absent (0) Present (1) |
| History Joint Locking | Subjective response to questioning | Absent (0) Present (1) |
| Mandibular Movements (normal values) Unassisted opening (40mm+) Assisted opening (42mm+) Lateral excursion (7mm+) Protrusion (7mm+) | Millimeter ruler | ≥ normal value (0) < normal value (1) |
| Mandibular Deviation (Normal: ≤2mm) | | ≤ 2mm (0) > 2mm (1) |
| | | 2000 (1) |

2.3 Statistics

Fisher's exact tests were performed to examine the frequency of presenting signs and symptoms in males and females. To examine the predictive value of quantitative disc displacement for changes of TMD signs and symptoms from T1 to T2 logistic regressions (binary and multinomial) were performed (Figure 2.2). The first step in both binary and multinomial logistic regressions is to compute the chi-square statistic. The significance test for the chi-square statistic is the statistical evidence of the presence of a relationship between the dependent variables (changes of TMD signs and symptoms) and independent variable (quantitative measures of MRI disc displacement). If the model chi-square test was significant, Wald test was performed to calculate the odds ratio and confidence interval (Figure 2.2). Wald test evaluates whether or not the independent variable is statistically significant in differentiating between the categories defined by the dependent variables. Both binary and multinomial logistic regressions do not make any assumption of normality, linearity and homogeneity of variance for the independent variables⁽³⁰⁾. The statistical significance was set at alpha=0.05 with Bonferroni correction.

FIGURE 2.2 STEPS IN LOGISTIC REGRESSION

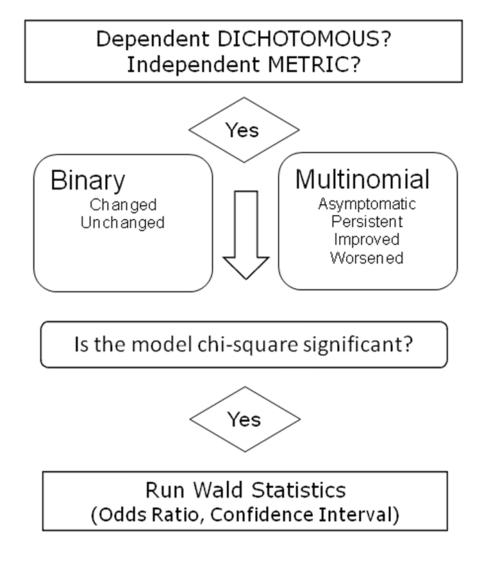

2.4 Results

Limited mandibular movements and associated right and left mean disc displacement in millimeters are presented in table 2.1A. Patients with limited mandibular movements were not common at T1 and T2. At baseline, clicking was the most common sign while joint pain and masticatory muscle pain were the most common symptoms (Table 2.1B). The signs and symptoms decreased in frequency over time except for right clicking and right crepitus (Table 2.1B). The frequencies of TMD signs and symptoms according to gender are presented in table 2.2. Although females were more likely than males to present with TMD signs and symptoms (Table 2.2), the frequencies of TMD signs and symptoms were not statistically different from expected frequencies at T1 and T2. Therefore, the subjects were not divided according to gender in logistic regression analyses.

TABLE 2.1AFREQUENCIES OF LIMITED MANDIBULAR MOVEMENTSAND ASSOCIATED MEAN AND SD OF MRI DD AT T1 AND T2

| | T1 | | | | T2 | | | | |
|---|----|-----------|-----------|-----------|----|-----------|-----------|------|------|
| | | Mean (SD) | | Mean (SD) | | | | Mean | (SD) |
| Limited Mand. Movts. | n | RDD (mm) | LDD (mm) | | n | RDD (mm) | LDD (mm) | | |
| Unassisted Opening | 2 | 2.7 (1.3) | 6.1 (3.4) | | 2 | 3.6 (2.6) | 2.4(1.9) | | |
| Assisted Opening | 2 | 2.7 (1.3) | 6.1 (3.4) | | 1 | 5.9 | 0.7 | | |
| Right Laterotrusion | 4 | 2.0 (2.3) | 2.4 (4.1) | | 3 | 4.2 (3.2) | 4.8 (3.5) | | |
| Left Laterotrusion | 1 | 3.6 | 8.5 | | 1 | 1.1 | 2.8 | | |
| Protrusion | 6 | 1.1 (1.4) | 2.7 (3.5) | | 5 | 2.4 (3.0) | 0.8 (0.3) | | |
| Deviation | 4 | 3.2 (1.7) | 4.7 (3.1) | | 3 | 3.0 (2.6) | 3.1 (2.6) | | |
| N=55; RDD=right disc displacement; LDD-left disc displacement | | | | | | | | | |

TABLE 2.1BFREQUENCIES OF TMD SIGNS AND SYMPTOMSAND ASSOCIATED MEAN AND SD OF DISC DISPLACEMENT

| | T1 | | | T2 | |
|------------|-------------|-----------|----|-----------|--|
| | n Mean (SD) | | n | Mean (SD) | |
| RIGHT | | RDD (mm) | | RDD(mm) | |
| Clicking | 16 | 4.0 (2.6) | 20 | 3.3 (2.5) | |
| Locking | 6 | 3.1 (2.9) | 6 | 3.2 (2.6) | |
| Crepitus | 2 | 2.1 (2.9) | 3 | 2.7 (2.3) | |
| CMP | 11 | 2.0 (2.6) | 7 | 3.1 (3.5) | |
| MMP | 20 | 2.6 (3.5) | 14 | 2.4 (2.4) | |
| Joint Pain | 22 | 2.3 (2.3) | 10 | 2.7 (3.3) | |
| LEFT | | LDD (mm) | | LDD (mm) | |
| Clicking | 22 | 3.1 (2.7) | 15 | 3.0 (2.8) | |
| Locking | 6 | 2.7 (2.1) | 5 | 3.8 (2.7) | |
| Crepitus | 6 | 2.2 (2.7) | 4 | 2.1 (1.8) | |
| CMP | 12 | 3.2 (3.4) | 8 | 3.0 (3.1) | |
| MMP | 20 | 2.7 (2.8) | 13 | 2.4 (2.2) | |
| Joint Pain | 21 | 1.9 (2.1) | 15 | 2.8 (2.5) | |
| N=55 | | | | | |

TABLE 2.2FREQUENCY OF TMD SS ACCORDING TO GENDER

| | T1 | | | T2 | |
|------------------------------|-------------|-------------|--|--------|------|
| | Female | Male | | Female | Male |
| RIGHT | | | | | |
| Clicking | 14 | 2 | | 15 | 5 |
| Locking | 5 | 1 | | 5 | 1 |
| Crepitus | 2 | 0 | | 1 | 2 |
| CMP | 9 | 2 | | 5 | 2 |
| MMP | 15 | 2 5 7 | | 12 | 2 |
| Joint Pain | 15 | 7 | | 8 | 2 |
| LEFT | | | | | |
| Clicking | 20 | 2 | | 12 | 3 |
| Locking | 5 | 1 | | 4 | 1 |
| Crepitus | 5 | 1 | | 2 | 2 |
| CMP | 10 | 2 | | 5 | 3 |
| MMP | 15 | 5 7 | | 10 | 32 |
| Joint Pain | 14 | 7 | | 13 | 2 |
| Limited Mandibular Movements | | | | | |
| U. Opening | 2 | 0 | | 2 | 0 |
| A. Opening | 2 2 3 | 0 | | 1 | 0 |
| R. Laterotrusion | | 1 | | 3 | 0 |
| L. Laterotrusion | 1 | 0 | | 1 | 0 |
| Protrusion | 5 | 1 | | 5 | 0 |
| Md. Deviation | 4 | 0 | | 3 | 0 |
| Male: n=17; Female: n=38 | | | | | |

Based on nominal scores for TMD signs and symptoms at T1 and T2 (Table 2.0), the TMD signs and symptoms were categorized as either changed (1) or unchanged (0) (Table 2.3). The changed category was consisted of improved (1-0) and worsened (0-1) TMD signs and symptoms while unchanged category was consisted of persistent (1-1) and free (0-0) of TMD signs and symptoms from T1 to T2. The changed category was assigned as the target category and analyzed with binary logistic regression (Table 2.5A). Moreover, the TMD signs and symptoms were categorized as asymptomatic (0-0), persistent (1-1), improved (1-0) and worsened (0-1) (Table 2.4) and analyzed with multinomial logistic regression (Table 2.6A). Because the most frequent category was asymptomatic, it was selected as the reference category. The minimum number of cases per independent variable was set at 5. Since the categories of joint locking, crepitus, cervical muscle pain, joint pain and limited range of mandibular movements were consisted of less than 5 subjects, they could not be analyzed (Table 2.4).

58

TABLE 2.3FREQUENCY OF CHANGED/UNCHANGED TMD SS FROM T1 TO T2

| | Unchanged | Changed |
|---------------------|-----------|---------|
| RIGHT | | |
| Clicking | 41 | 14 |
| Locking | 47 | 8 |
| Crepitus | 50 | 5 |
| CMP | 43 | 12 |
| MMP | 39 | 16 |
| Joint Pain | 35 | 20 |
| LEFT | | |
| Clicking | 35 | 20 |
| Locking | 48 | 7 |
| Crepitus | 45 | 10 |
| CMP | 41 | 14 |
| MMP | 36 | 19 |
| Joint Pain | 37 | 18 |
| ROMMs | | |
| Unassisted Op. | 53 | 2 |
| Assisted Op. | 52 | 3 |
| Right Laterotrusion | 48 | 7 |
| Left Laterotrusion | 53 | 2 |
| Protrusion | 46 | 9 |
| Deviation | 48 | 7 |

TABLE 2.4FREQUENCY OF CATEGORIES DEFINEDBY NOMINAL SCORES OF TMD SS FROM T1 TO T2

| | Asymptomatic | Worsened | Persistent | Improved |
|-----------------|--------------|----------|------------|----------|
| RIGHT | | | | |
| Clicking | 30 | 9 | 11 | 5 |
| Locking | 45 | 4 | 2 | 4 |
| Crepitus | 50 | 3 | 0 | 2 |
| CMP | 40 | 4 | 3 | 8 |
| MMP | 30 | 5 | 9 | 11 |
| Joint Pain | 29 | 4 | 6 | 16 |
| LEFT | | | | |
| Clicking | 25 | 8 | 7 | 15 |
| Locking | 46 | 3 | 2 | 4 |
| Crepitus | 45 | 4 | 0 | 6 |
| CMP | 38 | 5 | 3 | 6 |
| MMP | 29 | 6 | 7 | 13 |
| Joint Pain | 28 | 6 | 9 | 12 |
| ROMMs | | | | |
| Unassisted Op. | 52 | 1 | 1 | 1 |
| Assisted Op. | 52 | 1 | 0 | 2 |
| R.Laterotrusion | 48 | 3 | 0 | 4 |
| L.Laterotrusion | 53 | 1 | 0 | 1 |
| Protrusion | 45 | 4 | 1 | 5 |
| Deviation | 48 | 3 | 0 | 4 |

Binary logistic regression revealed that the chi-square test of RDD for ipsilateral joint locking was significant (p=0.002) (Table 2.5A). To determine whether or not changed joint clicking was significantly related to RDD, Wald statistics was performed (Table 2.5B). The results of Wald statistics revealed that RDD was significantly related (p=0.006) to joint locking (Table 2.6). The odds ratio between changed and unchanged joint locking was 1.691 with 95% confidence interval of 1.162 and 2.461. The classification accuracy rate was 81.8% (Table 2.5C).

TABLE 2.5ABINARY LOGISTIC REGRESSION

OVERALL TEST OF RELATIONSHIP BETWEEN MRI DD AND CHANGES DEFINED BY TMD SS (CHANGED OR UNCHANGED)

| Dependent | Independent | Chi ² | Р |
|--------------------------------|-------------|------------------|-------|
| RIGHT (Changed/Unchanged) | | | |
| СМР | RDD | .281 | .596 |
| MMP | RDD | .556 | .456 |
| Clicking | RDD | .402 | .526 |
| Locking | RDD | 10.077 | .002 |
| Crepitus | RDD | .039 | .844 |
| Joint Pain | RDD | .526 | .468 |
| LEFT (Changed/Unchanged) | | | |
| СМР | LDD | 4.307 | 0.038 |
| MMP | LDD | 0.053 | 0.819 |
| Clicking | LDD | 3.801 | 0.051 |
| Locking | LDD | 4.04 | 0.044 |
| Crepitus | LDD | 0.008 | 0.931 |
| Joint Pain | LDD | 0.169 | 0.681 |
| Bonferroni corrected α= 0.0083 | | | |

TABLE 2.5BRELATIONSHIP BETWEEN MRI RDD & JOINT LOCKINGFROM T1 TO T2

| | | В | S.E. | Wald | df | Sig. | Exp(B) | 95% C.I.for EXP(B) | |
|---------------------|----------|--------|------|--------|----|------|--------|--------------------|-------|
| | | | | | | | | Lower | Upper |
| Step 1 ^a | RDD | .525 | .191 | 7.539 | 1 | .006 | 1.691 | 1.162 | 2.461 |
| | Constant | -3.480 | .898 | 15.019 | 1 | .000 | .031 | | |

TABLE 2.5BACCURACY RATE OF MRI RDD IN PREDICTING CHANGES OF
IPSILATERAL JOINT LOCKING FROM T1 TO T2

| Observed | | Predicted | | | | |
|--------------------|-----------|-----------|---------|--------------------|--|--|
| | | LocR | Ch | Percentage Correct | | |
| | | Unchanged | Changed | | | |
| Right Locking | Unchanged | 45 | 2 | 95.7 | | |
| | Changed | 8 | 0 | .0 | | |
| Overall Percentage | | | | 81.8 | | |

Multinomial logistic regression revealed that the chi-square test of RDD for ipsilateral joint clicking was significant (p=0.003) (Table 2.6A). To determine which category of joint clicking was significantly related to RDD, Wald statistics was performed (Table 2.6B). The results of Wald statistics revealed that RDD was significantly related (p=0.002) to persistent clicking from T1 to T2. The odds ratio between persistent clicking group and reference group (asymptomatic category) was 1.758 with 95% confidence interval of 1.237 and 2.499. The classification accuracy rate was 65.5% (Table 2.6C).

TABLE 2.6AMULTINOMIAL REGRESSION ANALYSIS

OVERALL TEST OF RELATIONSHIP BETWEEN MRI DD AND CATEGORIES DEFINED BY TMD SS (ASYMPTOMATIC, PERSISTENT, WORSENED AND IMPROVED)

| RIGHT | Predictor | Chi ² | Р | | | | | |
|---------------------------------------|-----------|------------------|-------|--|--|--|--|--|
| MMP | RDD | 0.908 | 0.823 | | | | | |
| Clicking | RDD | 13.858 | 0.003 | | | | | |
| Bonferroni corrected α= 0.025 | | | | | | | | |
| LEFT | | | | | | | | |
| MMP | LDD | 1.202 | 0.753 | | | | | |
| Clicking | LDD | 7.435 | 0.059 | | | | | |
| Bonferroni corrected α = 0.025 | | | | | | | | |

TABLE 2.6BRELATIONSHIP BETWEEN MRI RDD & CATEGORIES OFIPSILATERAL JOINT CLICKING FROM T1 TO T2

| Categories of Right Clicking | | | | | | | 95% C.I. | | |
|--|-----------|-------|-------|--------|----|-------|---------------|-------|-------|
| | | Coef | SE | Wald | df | Р | Odds Ratio | Lower | Upper |
| Improved | Intercept | -2.74 | 0.808 | 11.506 | 1 | 0.001 | | | |
| (1-0) | RDD | 0.42 | 0.214 | 3.841 | 1 | 0.05 | 1.521 | 1 | 2.314 |
| Persistent (1-1) | Intercept | -2.51 | 0.698 | 12.927 | 1 | 0 | | | |
| | RDD | 0.564 | 0.179 | 9.891 | 1 | 0.002 | 1.758 | 1.237 | 2.499 |
| Worsened | Intercept | -1.52 | 0.511 | 8.9 | 1 | 0.003 | | | |
| (0-1) | RDD | 0.191 | 0.18 | 1.123 | 1 | 0.289 | 1.21 | 0.85 | 1.722 |
| Reference category: Asymptomatic (0-0) | | | | | | | | | |

TABLE 2.6CACCURACY RATE OF MRI RDD IN PREDICTING CATEGORIES OFIPSILATERAL CLICKING FROM T1 TO T2

| | Predicted | | | | | | |
|---------------------------|-----------|------------|----------|--------------|---------|--|--|
| Categories of R. Clicking | Improved | Persistent | Worsened | Asymptomatic | Correct | | |
| Improved | 0 | 2 | 0 | 3 | 0.0% | | |
| Persistent | 0 | 7 | 0 | 4 | 63.6% | | |
| Worsened | 0 | 2 | 0 | 7 | 0.0% | | |
| Asymptomatic | 0 | 1 | 0 | 29 | 96.7% | | |
| Overall Percentage | 0.0% | 21.8% | 0.0% | 78.2% | 65.5% | | |

2.5 Discussion

The range of mandibular movements is an important parameter with which to evaluate dysfunction and pain of the TMJ complex⁽³¹⁾. Reduced jaw movements may indicate intracapsular and/or muscular dysfunction⁽³²⁾. Based on our data, it appears that there is no association between TMJ disc displacement and reduced mandibular range of mouth opening in an adolescent sample under investigation (Table 2.1A).

Williamson⁽³³⁾ examined 6 to 16-year-old pre-orthodontic patients and found that 35% had muscle tenderness or TMJ clicking. Gazit et al⁽³⁴⁾ utilizing a sample of 369 Israeli school children, reported that the most common sign of dysfunction were joint sounds (35.8%) which increased with age from 28% in the youngest to 44.3% in the oldest children. They also reported that the second most common symptom was joint sensitivity (30.4%), followed by sensitivity of superficial muscles (20%). Keeling et al⁽³⁵⁾ evaluated 3428 grade school Caucasian and African children (6-12 years old) and found that 10% of the subjects had TMJ sounds. Joint clicking, joint pain and masticatory muscle pain are also common in our sample (Table 2.1B). Variation in reported prevalences may be related to differences in methods of evaluation, subject characteristics, clinical examination procedures and diagnostic criteria⁽³⁶⁾.

Several studies suggest that disc displacement generally progresses to joint locking⁽³⁷⁾. To test this hypothesis, Könönen et al⁽³⁸⁾ followed and evaluated by clinical examination 128 young Finnish subjects at ages 14. 15, 18, and 23 years. They found that reported joint clicking increased significantly with age, but no subject developed locking. Our study suggests that clinical evidence of TMJ disc displacement (clicking and locking) can remain unchanged, improve or worsen over a 4-year interval. Approximately half of the subjects without clicking at initial evaluation remained without clicking four years later (Table 2.4). Approximately 20% of subjects with right clicking at initial evaluation still had clicking at follow up and approximately 13% of subjects continued to have left TMJ clicking. Approximately 16% of subjects without right clicking at initial assessment had right clicking at the follow up assessment. Approximately 9% of right TMJs and 27% of left TMJs had resolution of clicking. Approximately 6% of joints developed locking, approximately 4% of joints had continued locking and approximately 7% had resolution of locking over the study period.

Based on binary logistic regression, RDD has significant association with the ipsilateral joint locking. It should be noted however that subjects with improvement and subjects who developed joint locking between T1 and T2 were grouped together under a single category (i.e., changed). Similarly, subjects with persistent joint locking were grouped with subjects who consistently had no joint locking from T1 to T2 under a single category (i.e., unchanged). In the same manner, this grouping was applied to the rest TMD signs or symptoms under investigation in this study to increase sample size within groups and to assess if disc position had overall predictive value for changes of TMD sign or symptom. Recognizing that subjects who demonstrated improvement may have a different association with disc position than subjects who had worsened signs and/or symptoms, further analysis with multinomial regression was undertaken utilizing sign or symptom change subcategories. For statistical analysis, the minimum number of subjects per group to be included was set at 5 subjects. This prevented subcategories of joint locking, crepitus, joint pain, cervical muscle pain, and limited range of mandibular movements (Table 2.4) from being considered in the multinomial logistic regression. Thus, only the predictive value of disc displacement for clicking and masticatory muscle pain was analyzed (2.6A).

The multinomial logistic regression showed that RDD can distinguish subjects with persistent ipsilateral clicking from those who were persistently free of ipsilateral clicking from T1 to T2 (Table 2.6B). These findings indicate that clinical assessment of right joint clicking, over the study period, is consistent with MRI determination of disc displacement. Left disc displacement was not associated with ipsilateral clicking in our study. This may be related to the preference of the subjects to masticate on the right side⁽³⁹⁾. It has been shown that individuals who prefer to masticate unilaterally tend to develop ipsilateral temporomandibular dysfunction⁽⁴⁰⁾. For instance, Dienberger et al⁽³⁹⁾ examined 4068 subjects by means of a questionnaire and reported that 1855 (45.4%) exhibited unilateral mastication and 1188 (64%) preferred the right side. They concluded that the masticatory side of preference was significantly associated with some asymmetric factors of the orofacial system such as unilateral pain in facial muscles or the TMJ, subjective unilateral joint clicking and asymmetric tooth loss.

Although this is the first study to evaluate the association of quantitative measurement of disc displacement with the natural course of TMJ signs of symptoms in adolescents, there are definite limitations. Unfortunately missing clinical evaluation data at T2 reduced the sample size, which limited the statistical analysis. To reduce the number of subgroups, muscle tenderness was classified as present or absent. Cases with a single region of muscle tenderness were grouped with cases with multiple regions of muscle tenderness. If sample size were larger, it would have allowed use of a tenderness of palpation index expressed as a ratio of tender sites to total number of sites palpated^(29,41).

Disc displacement was assessed only in the sagittal plane using the center MRI slice. Medial disc displacements were not evaluated.

Furthermore disc displacement may occur in a rotational direction with more disc displacement at the medial or lateral pole than at the centre slice. Utilization of just anterior disc displacement at the center of the joint underestimates the true frequency of displacement. The findings of our study suggest that quantitative MRI disc displacement is not predictive of progression of TMD signs and symptoms in adolescents.

2.5 REFERENCES

1 Okeson J P. Management of temporomandibular disorders and occlusion. . St. Louis, Missouri: Mosby, Inc., 2003.

2 Eriksson L, Westesson P L, Rohlin M. Temporomandibular joint sounds in patients with disc displacement. Int.J.Oral Surg. 1985 Oct; 14: 428-436.

3 Ohnuki T, Fukuda M, Nakata A, et al. Evaluation of the position, mobility, and morphology of the disc by MRI before and after four different treatments for temporomandibular joint disorders. Dentomaxillofac.Radiol. 2006 Mar; 35: 103-109.

4 Farrar W B. Differentiation of temporomandibular joint dysfunction to simplify treatment. J.Prosthet.Dent. 1972 Dec; 28: 629-636.

5 Gelb H. An orthopedic approach to occlusal imbalance and temporomandibular joint dysfunction. Dent.Clin.North Am. 1979 Apr; 23: 181-197.

6 Lundh H, Westesson P L, Kopp S, Tillstrom B. Anterior repositioning splint in the treatment of temporomandibular joints with reciprocal clicking: comparison with a flat occlusal splint and an untreated control group. Oral Surg.Oral Med.Oral Pathol. 1985 Aug; 60: 131-136.

7 Moloney F, Howard J A. Internal derangements of the temporomandibular joint. III. Anterior repositioning splint therapy. Aust.Dent.J. 1986 Feb; 31: 30-39.

8 Okeson J P. Long-term treatment of disk-interference disorders of the temporomandibular joint with anterior repositioning occlusal splints. J.Prosthet.Dent. 1988 Nov; 60: 611-616.

9 Anastassaki A, Magnusson T. Patients referred to a specialist clinic because of suspected temporomandibular disorders: a survey of 3194 patients in respect of diagnoses, treatments, and treatment outcome. Acta Odontol.Scand. 2004 Aug; 62: 183-192.

10 Dao T T, Lavigne G J. Oral splints: the crutches for temporomandibular disorders and bruxism? Crit.Rev.Oral Biol.Med. 1998; 9: 345-361.

11 Manco L G, Messing S G. Splint therapy evaluation with direct sagittal computed tomography. Oral Surg.Oral Med.Oral Pathol. 1986 Jan; 61: 5-11.

12 Manzione J V, Tallents R, Katzberg R W, Oster C, Miller T L. Arthrographically guided splint therapy for recapturing the temporomandibular joint meniscus. Oral Surg.Oral Med.Oral Pathol. 1984 Mar; 57: 235-240.

13 Kirk W S,Jr. Magnetic resonance imaging and tomographic evaluation of occlusal appliance treatment for advanced internal derangement of the temporomandibular joint. J.Oral Maxillofac.Surg. 1991 Jan; 49: 9-12. 14 Kircos L T, Ortendahl D A, Mark A S, Arakawa M. Magnetic resonance imaging of the TMJ disc in asymptomatic volunteers. J.Oral Maxillofac.Surg. 1987 Oct; 45: 852-854.

15 Katzberg R W. Temporomandibular joint imaging. Anesth.Prog. 1990 Mar-Jun; 37: 121-126.

16 Kurita K, Westesson P L, Yuasa H, Toyama M, Machida J, Ogi N. Natural course of untreated symptomatic temporomandibular joint disc displacement without reduction. J.Dent.Res. 1998 Feb; 77: 361-365.

17 Sato S, Goto S, Nasu F, Motegi K. Natural course of disc displacement with reduction of the temporomandibular joint: changes in clinical signs and symptoms. J.Oral Maxillofac.Surg. 2003 Jan; 61: 32-34.

18 Carlsson G E. Long-term effects of treatment of craniomandibular disorders. Cranio 1985 Sep-Dec; 3: 337-342.

19 Yatani H, Minakuchi H, Matsuka Y, Fujisawa T, Yamashita A. The longterm effect of occlusal therapy on self-administered treatment outcomes of TMD. J.Orofac.Pain 1998 Winter; 12: 75-88.

20 National Institute of Health. Management of temporomandibular disorders. Bethesda: NIH Technology Assessment Conference, 1996.

21 Hall M B, Brown R W, Baughman R A. Histologic appearance of the bilaminar zone in internal derangement of the temporomandibular joint. Oral Surg.Oral Med.Oral Pathol. 1984 Oct; 58: 375-381.

22 Isberg A, Isacsson G, Johansson A S, Larson O. Hyperplastic softtissue formation in the temporomandibular joint associated with internal derangement. A radiographic and histologic study. Oral Surg.Oral Med.Oral Pathol. 1986 Jan; 61: 32-38.

23 Okeson J P. Joint intracapsular disorders: diagnostic and nonsurgical management considerations. Dent.Clin.North Am. 2007 Jan; 51: 85-103, vi.

24 Dolwick M F. Intra-articular disc displacement. Part I: Its questionable role in temporomandibular joint pathology. J.Oral Maxillofac.Surg. 1995 Sep; 53: 1069-1072.

25 Drace J E, Enzmann D R. Defining the normal temporomandibular joint: closed-, partially open-, and open-mouth MR imaging of asymptomatic subjects. Radiology 1990 Oct; 177: 67-71.

26 Nebbe B, Major P W, Prasad N G, Hatcher D. Quantitative assessment of temporomandibular joint disk status. OralSurg.OralMed.Oral Pathol.Oral Radiol.Endod. 1998 May; 85: 598-607.

27 Sutton D I, Sadowsky P L, Bernreuter W K, McCutcheon M J, Lakshminarayanan A V. Temporomandibular joint sounds and condyle/disk relations on magnetic resonance images. Am.J.Orthod.Dentofacial Orthop. 1992 Jan; 101: 70-78. 28 Silverstein R, Dunn S, Binder R, Maganzini A. MRI assessment of the normal temporomandibular joint with the use of projective geometry. Oral Surg.Oral Med.Oral Pathol. 1994 May; 77: 523-530.

29 Fricton J R, Schiffman E L. Reliability of a craniomandibular index. J.Dent.Res. 1986 Nov; 65: 1359-1364.

30 Hosmer D W, Lemeshow S. Applied Logistic Regression. 2nd ed, pp 392. New York: Wiley, John & Sons, Incorporated, 2000.

31 Westling L, Helkimo E. Maximum jaw opening capacity in adolescents in relation to general joint mobility. J.Oral Rehabil. 1992 Sep; 19: 485-494.

32 Miller V J, Bookhan V, Brummer D, Singh J C. A mouth opening index for patients with temporomandibular disorders. J.Oral Rehabil. 1999 Jun; 26: 534-537.

33 Williamson E H. Temporomandibular dysfunction in pretreatment adolescent patients. Am.J.Orthod. 1977 Oct; 72: 429-433.

34 Gazit E, Lieberman M, Eini R, et al. Prevalence of mandibular dysfunction in 10-18 year old Israeli schoolchildren. J.Oral Rehabil. 1984 Jul; 11: 307-317.

35 Keeling S D, McGorray S, Wheeler T T, King G J. Risk factors associated with temporomandibular joint sounds in children 6 to 12 years of age. Am.J.Orthod.Dentofacial Orthop. 1994 Mar; 105: 279-287.

36 Emshoff R, Innerhofer K, Rudisch A, Bertram S. Relationship between temporomandibular joint pain and magnetic resonance imaging findings of internal derangement. Int.J.Oral Maxillofac.Surg. 2001 Apr; 30: 118-122.

37 Dolwick M F. Disc preservation surgery for the treatment of internal derangements of the temporomandibular joint. J.Oral Maxillofac.Surg. 2001 Sep; 59: 1047-1050.

38 Kononen M, Waltimo A, Nystrom M. Does clicking in adolescence lead to painful temporomandibular joint locking? Lancet 1996 Apr 20; 347: 1080-1081.

39 Diernberger S, Bernhardt O, Schwahn C, Kordass B. Self-reported chewing side preference and its associations with occlusal, temporomandibular and prosthodontic factors: results from the populationbased Study of Health in Pomerania (SHIP-0). J.Oral Rehabil. 2008 Aug; 35: 613-620.

40 Hoogmartens M J, Caubergh M A. Chewing side preference during the first chewing cycle as a new type of lateral preference in man. Electromyogr.Clin.Neurophysiol. 1987 Feb; 27: 3-6.

41 Fricton J R, Schiffman E L. The craniomandibular index: validity. J.Prosthet.Dent. 1987 Aug; 58: 222-228.

CHAPTER 3

CLINICAL APPLICATION

3.1 INTRODUCTION

Internal derangement of the TMJ is a functional disorder frequently due to anterior and/or medial displacement of the articular disc⁽¹⁾. Historically, disc displacement of the TMJ was described as a progressive disorder⁽²⁻⁴⁾. In the 1950s, Ireland⁽⁵⁾ believed that disc displacement typically progressed to osteoarthritis. Subsequent publications⁽⁶⁻⁸⁾ theorized that disc displacement exposes the underlying articular tissues to excessive loading which inevitably lead to degenerative changes. Hence, disc displacement was classified into four consecutive clinical stages⁽⁹⁾: Stage one was described as disc displacement with reduction; stage two as disc displacement with reduction and intermittent locking; stage three as disc displacement without reduction (closed lock); stage four as disc displacement without reduction and perforation of the disc (degenerative joint disease).

However, longitudinal data suggest that disc displacement of the TMJ may not progress in most cases⁽¹⁰⁾. Moreover, studies show that the signs and symptoms associated with disc displacement with reduction and without reduction often improve over time without therapy⁽¹¹⁾. Sato et al⁽¹¹⁾ showed that reciprocal clicking remained unchanged in 79% and disappeared in 23.8% of their patient population. Four patients (16.7%) in whom clicking disappeared had a normal mouth opening, and only one patient developed locking (4.2%). Moreover, Kurita et al⁽¹²⁾ followed 40 patients who had disc displacement without reduction for 2.5 years without treatment. At the end of the 2.5 year follow-up period, 17 patients (42.5%) were asymptomatic, 13 (32.5%) had improved, and only 10 (25%) continued to be symptomatic or had requested treatment.

Although epidemiological evidence has shown that disc displacement is not a progressive condition in the majority of cases, it is not clear which patients have the greatest risk for progressing to more advanced stages. Therefore, understanding the natural course of disc displacement and its associated signs and symptoms is useful in diagnosis, treatment decisions and prognosis.

3.2 STUDY LIMITATIONS

The first limitation of the study pertains to sample size. The authors of Applied Logistic Regression⁽¹³⁾, suggested 10 subjects as the minimum number of dependent variables per independent variable in logistic regression. Since most of the subjects were asymptomatic at T1 and T2, worsened, persistent and improved categories consisted of subjects less than 10 (Table 2.4).

The second limitation of the study was that the subjects were not obtained through random sampling. Randomization is important for two reasons: First, it provides a sample that is not biased, and second, it meets the requirements for statistical validity⁽¹⁴⁾. Because the subjects were recruited through convenience sampling (i.e., from a pool of patients who were waiting for orthodontic treatment at the graduate orthodontic clinic in University of Alberta and in private clinics in Edmonton), our study sample might be biased. It is unlikely that the subjects selected had similar distribution of TMD signs and symptoms as the target population. Therefore we cannot generalize the results to the population and any statement generalizing the results beyond the actual sample tested must be stated with caution. The results may be extrapolated only to a targeted and narrowly defined population (i.e., preorthodontic adolescent patients).

The third limitation of this study was that disc displacement was analyzed in one dimension only (i.e., sagittal). Since the articular disc may also be displaced in latero-medially direction⁽¹⁵⁾, evaluation of disc displacement in transverse direction⁽¹⁶⁾ is equally important. Complementary coronal plane MR images have been suggested for optimum TMJ evaluation of rotational disc displacements⁽¹⁷⁾. This information was available on the MRI for the Edmonton sample and available for future study.

The fourth limitation of this study relates to rater reliability. Although a standardized examination chart was used to help obtain reproducible records of TMD signs and symptoms, the consistency of the rater in

acquiring this data was not tested for reliability or drift of clinical examination skill.

Lastly, limitations in mandibular movements were analyzed as dichotomous rather than continuous variables. There seems to be a general need in clinical practice to label individuals as having or not having an attribute of a disease. The most common argument seems to be simplicity. A binary split leads to a simple comparison of groups of individuals with high or low values of the measurement. Fricton⁽¹⁹⁾ determined the optimal cut point for assisted mouth opening to be 42 mm, but this does not mean that 40 mm is abnormal. This dichotomization may yield misleading results since not everyone below the normal value is abnormal and subjects who have abnormal mandibular opening may also exhibit normal value. Various perceived advantages of dichotomizing continuous variables generally cannot be supported⁽¹⁸⁾.

3.3 CLINICAL IMPLICATIONS

The data currently available from our study indicates poor association between clinical signs and symptoms and quantitative determination of internal derangement by MRI in the adolescent sample. Sample size may be the greatest limiting factor in this regard. Our analysis, however, showed that quantitative MRI disc displacement can distinguish subjects with persistent right clicking from those who were persistently free of ipsilateral clicking from T1 to T2 (table 2.6). This finding suggests persistent relationship between the right clinical sign of joint sounds over time and initial determination of ipsilateral disc displacement by MRI. Based on our results, it appears that TMJ disc displacement does not necessary cause limitation of mandibular movements in majority of cases.

3.4 DIRECTIONS FOR FUTURE STUDIES

Pain is a protective biological system essential for survival⁽²⁰⁾. Individuals who are unable to perceive pain are prone to injury due to the absence of self-preserving responses to everyday noxious events⁽²¹⁾. However, when pain persists beyond healing time, it becomes an unpleasant and emotionally arousing sensory experience requiring medical and psychological attention.

TMD pain is an etiological factor for psychosocial impairment and decreased quality of life in a significant segment of the clinical population⁽²²⁾. It has a prevalence of about 8% in males and 15% in females of all ages in North American population⁽²²⁾. Huang et al⁽²³⁾ examined 469 Caucasian individuals according to RDC and found that 20.7% of the subjects had myofascial pain, 4.3% had arthralgia, and 33.5% had myofascial pain with arthralgia. 31% of the subjects in the three pain groups had diagnoses of disc displacement. Our data showed that masticatory muscle pain and TM joint pain are the most common

TMD symptoms. The prevalence pattern reported in previous studies and observed in present study suggests that investigations should be directed at managing pain associated with TM joint dysfunction. Currently, our ability to satisfactorily manage persistent TMD pain is inadequate⁽²⁴⁾.

Identifying specific genetic elements of pain perception is emerging as key for creating new and individualized pharmacotherapy for chronic pain. For example, recognition of the role of voltage-gated sodium channel in pain perception⁽²⁵⁻²⁷⁾ stimulated the search for analgesics that selectively target this sodium channel subunit⁽²⁵⁾. In 1976, Marbach and Levitt⁽²⁸⁾ reported that patients with facial pain conditions had increased urinary levels of catecholamine metabolites and diminished erythrocytic catecholamine-Omethyltransferase (COMT) activity. Recent study⁽²⁹⁾ identified three major COMT variants (haplotypes) associated with myogenous pain in subjects with TMD: low pain sensitivity (LPS), average pain sensitivity (APS) and high pain sensitivity (HPS). The LPS haplotype was associated with low pain sensitivity; APS was associated with higher pain sensitivity and HPS with the highest pain sensitivity. Collectively, these three haplotypes account for 11% of the variability in pain perception. Further research should focus on the application of these findings into clinical practice. Further in the future, gene therapy might be employed for chronic pain refractory to pharmacotherapy. The challenge will be to understand the

86

interactions between genes, hormones, cytokines, and between genes and environmental risk factors for TMDs⁽³⁰⁾.

3.5 REFERENCES

1 Sembronio S, Robiony M, Politi M. Disc-repositioning surgery of the temporomandibular joint using bioresorbable screws. Int.J.Oral Maxillofac.Surg. 2006 Dec; 35: 1149-1152.

2 Dolwick M F, Katzberg R W, Helms C A. Internal derangements of the temporomandibular joint: fact or fiction? J.Prosthet.Dent. 1983 Mar; 49: 415-418.

3 Kaplan A. Natural history of internal derangement of the temporomandibular joint. In Thomas M, Bronstein S (eds) *Arthroscopy of the temporomandibular joint*. pp 70-74. Philadelphia: WB Saunders, 1991.

4 Heffez L. Surgery for internal derangement of the temporomandibular joint. In Peters L, Indresano T, Marciani R, Roser S (eds) *Principles of oral and maxillofacial surgery*. pp 1933-1935. Philadelphia: J.B. Lippincott, 1992.

5 Ireland V E. Problem of "the clicking jaw". Dent.Dig. 1951 Dec; 57: 549-554.

6 Topazian R G. Comparison of gap and interposition arthroplasty in the treatment of temporomandibular joint ankylosis. J.Oral Surg. 1966 Sep; 24: 405-409.

7 Laskin D M. Role of the meniscus in the etiology of posttraumatic temporomandibular joint ankylosis. Int.J.Oral Surg. 1978 Aug; 7: 340-345.

8 Glineburg R W, Laskin D M, Blaustein D I. The effects of immobilization on the primate temporomandibular joint: a histologic and histochemical study. J.Oral Maxillofac.Surg. 1982 Jan; 40: 3-8.

9 Barkin S, Weinberg S. Internal derangements of the temporomandibular joint: the role of arthroscopic surgery and arthrocentesis.J.Can.Dent.Assoc. 2000 Apr; 66: 199-203.

10 de Leeuw R, Boering G, Stegenga B, de Bont L G. Clinical signs of TMJ osteoarthrosis and internal derangement 30 years after nonsurgical treatment. J.Orofac.Pain 1994 Winter; 8: 18-24.

11 Sato S, Goto S, Nasu F, Motegi K. Natural course of disc displacement with reduction of the temporomandibular joint: changes in clinical signs and symptoms. J.Oral Maxillofac.Surg. 2003 Jan; 61: 32-34.

12 Kurita K, Westesson P L, Yuasa H, Toyama M, Machida J, Ogi N. Natural course of untreated symptomatic temporomandibular joint disc displacement without reduction. J.Dent.Res. 1998 Feb; 77: 361-365.

13 Hosmer D W, Lemeshow S. Applied Logistic Regression. 2nd ed, pp 392. New York: Wiley, John & Sons, Incorporated, 2000.

14 Portney L G, Walkins M R. Foundations of clinical research: Applications to practice. . East Norwalk, Conn: Appleton and Lange, 1993.

15 Westesson P L. Double-contrast arthrotomography of the temporomandibular joint: introduction of an arthrographic technique for

visualization of the disc and articular surfaces. J.Oral Maxillofac.Surg. 1983 Mar; 41: 163-172.

16 Silverstein R, Dunn S, Binder R, Maganzini A. MRI assessment of the normal temporomandibular joint with the use of projective geometry. Oral Surg.Oral Med.Oral Pathol. 1994 May; 77: 523-530.

17 Brooks S L, Westesson P L. Temporomandibular joint: value of coronal MR images. Radiology 1993 Aug; 188: 317-321.

18 MacCallum R C, Zhang S, Preacher K J, Rucker D D. On the practice of dichotomization of quantitative variables. Psychol.Methods 2002 Mar; 7: 19-40.

19 Fricton J. Myogenous temporomandibular disorders: diagnostic and management considerations. Dent.Clin.North Am. 2007 Jan; 51: 61-83.

20 Nash T P. What use is pain? Br.J.Anaesth. 2005 Feb; 94: 146-149.

21 Ervin F R, Sternbach R A. Hereditary insensitivity to pain. Trans.Am.Neurol.Assoc. 1960; 85: 70-74.

22 Von Korff M, Dworkin S F, Le Resche L, Kruger A. An epidemiologic comparison of pain complaints. Pain 1988 Feb; 32: 173-183.

23 Huang G J, LeResche L, Critchlow C W, Martin M D, Drangsholt M T. Risk factors for diagnostic subgroups of painful temporomandibular disorders (TMD). J.Dent.Res. 2002 Apr; 81: 284-288. 24 Carr D. The Spectrum of Pain. : McMahan Publishing Group, 2004.

25 Cox J J, Reimann F, Nicholas A K, et al. An SCN9A channelopathy causes congenital inability to experience pain. Nature 2006 Dec 14; 444: 894-898.

26 Waxman S G. Neurobiology: a channel sets the gain on pain. Nature 2006 Dec 14; 444: 831-832.

27 Fertleman C R, Baker M D, Parker K A, et al. SCN9A mutations in paroxysmal extreme pain disorder: allelic variants underlie distinct channel defects and phenotypes. Neuron 2006 Dec 7; 52: 767-774.

28 Marbach J J, Levitt M. Erythrocyte catechol-O-methyltransferase activity in facial pain patients. J.Dent.Res. 1976 Jul-Aug; 55: 711.

29 Diatchenko L, Slade G D, Nackley A G, et al. Genetic basis for individual variations in pain perception and the development of a chronic pain condition. Hum.Mol.Genet. 2005 Jan 1; 14: 135-143.

30 Stohler S S. The End of an Era: Orofacial Pain Enters the Genomic Age: Implications and Opportunities for Research and the Care of Patients. In Turp J C, Sommer C, Hugger A (eds) The Puzzle of Orofacial Pain. Integrating Research into Clinical Management. Pain Headache. pp 236-247. Basel: Karger, 2007.